

Anterior Neck Muscles

mylohyoid

masseter

diagastric
(two bellies)

Andrew 2005



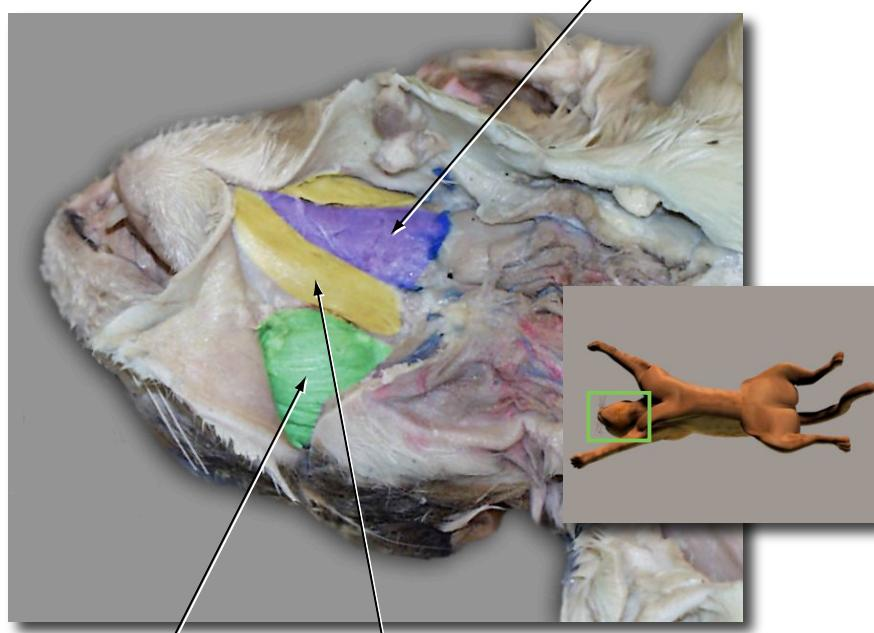

Anterior Chest Muscles

deltoid

pectoralis minor

pectoantebrachialis

pectoralis major

Andrew 2005



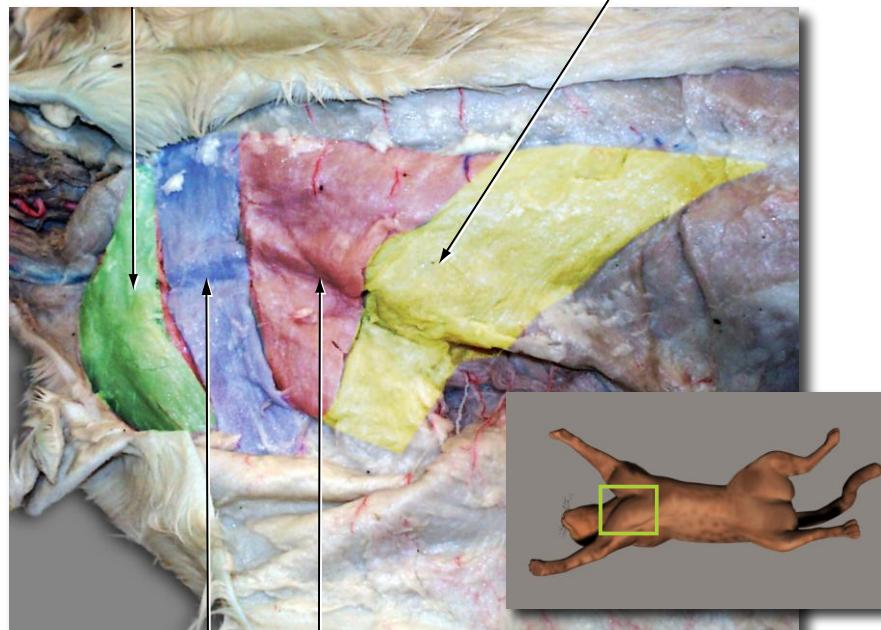

Abdominal muscles

transversus abdominus internal obliques external obliques rectus abdominus linea alba (midline)

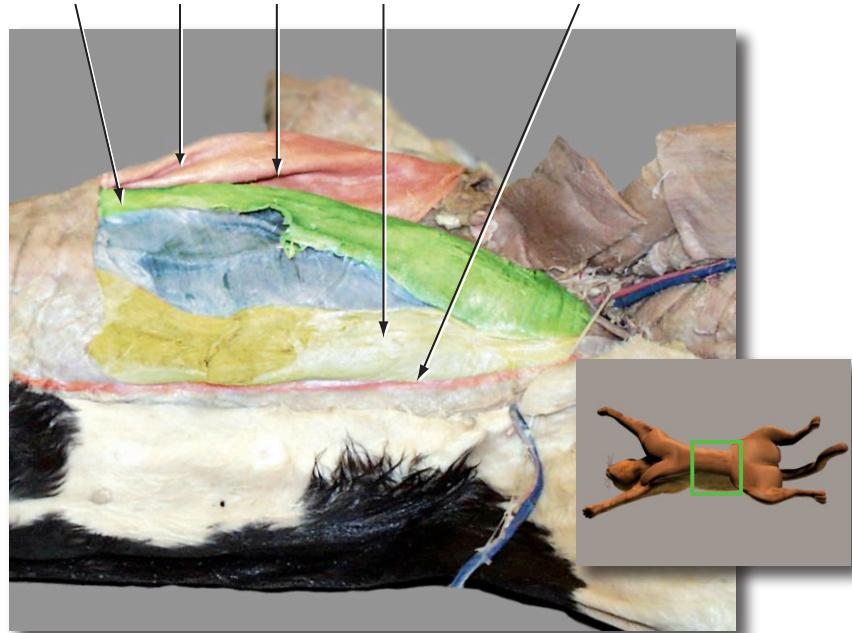

André 2005

Posterior Chest and Trunk Muscles

trapezius





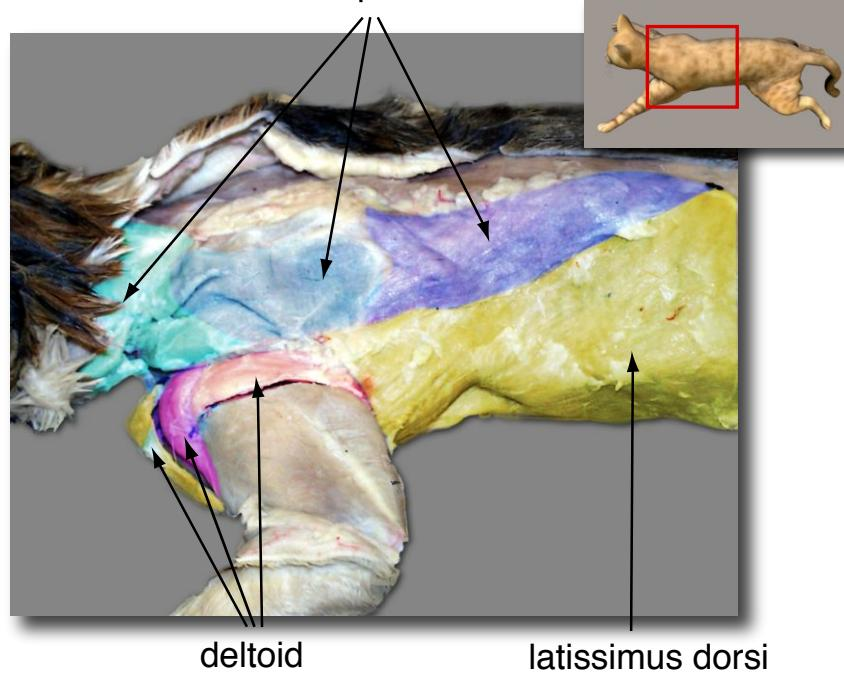

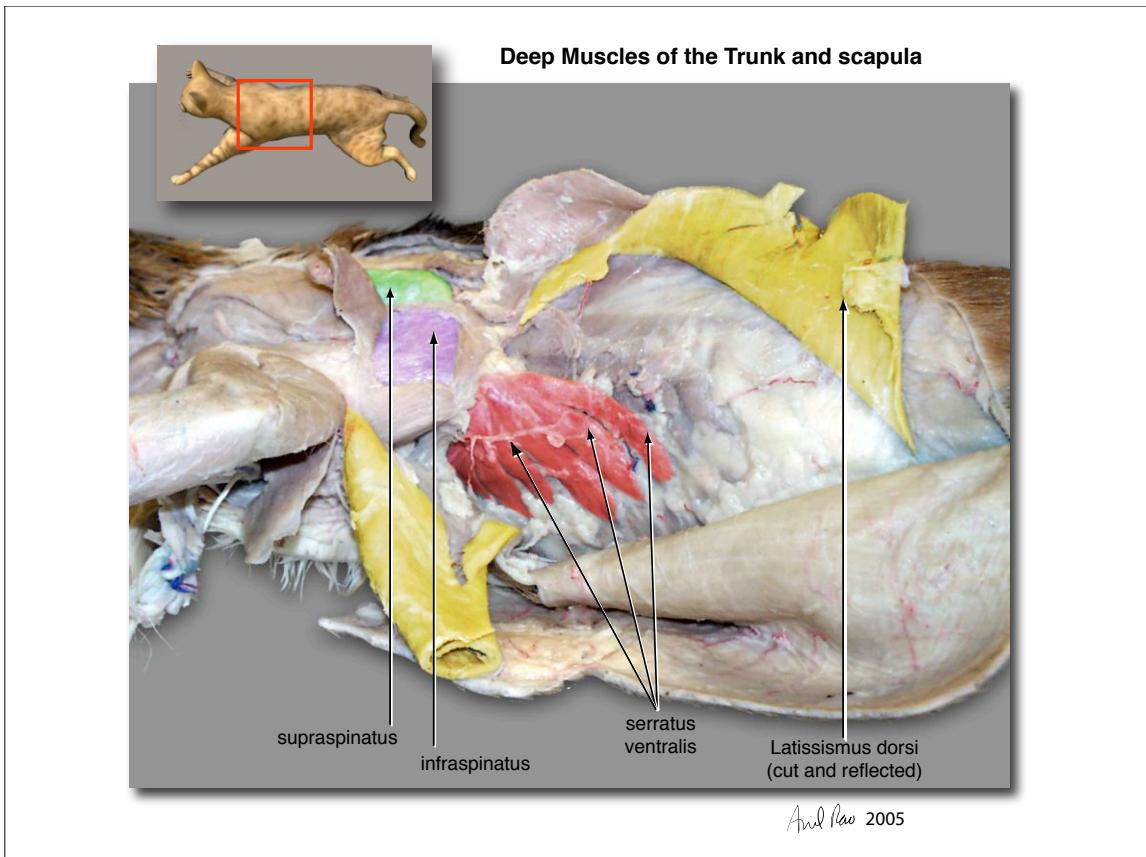

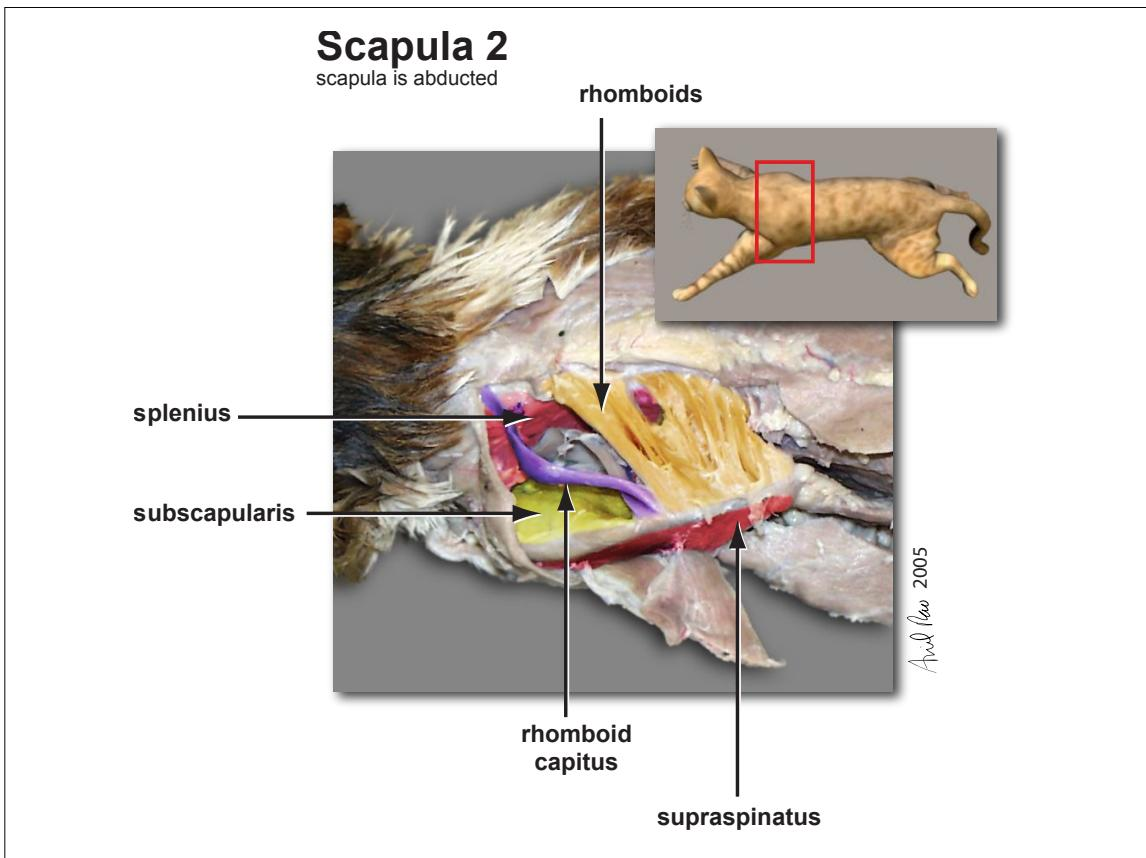

Lateral arm

