Lateral Upper Arm



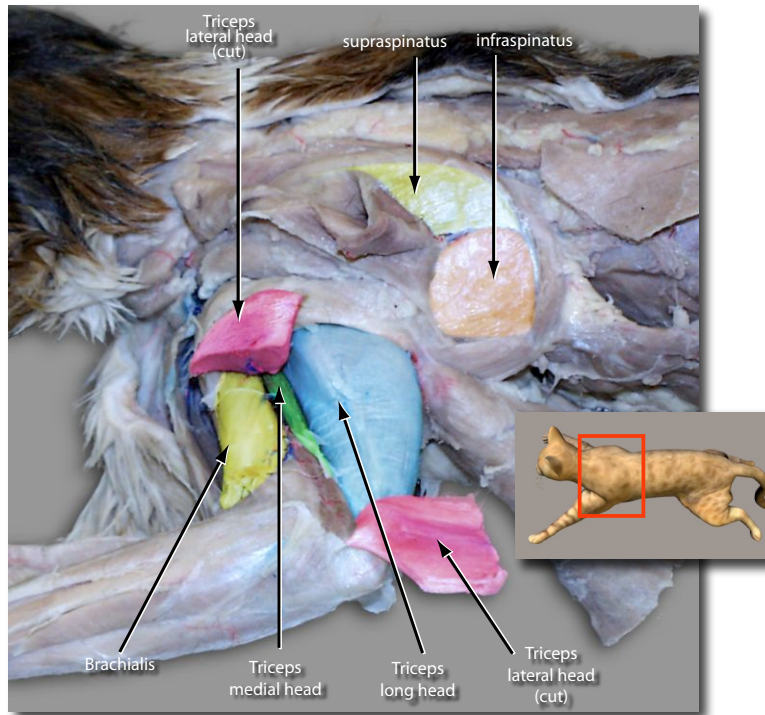

And Rao 2005

Medial forearm



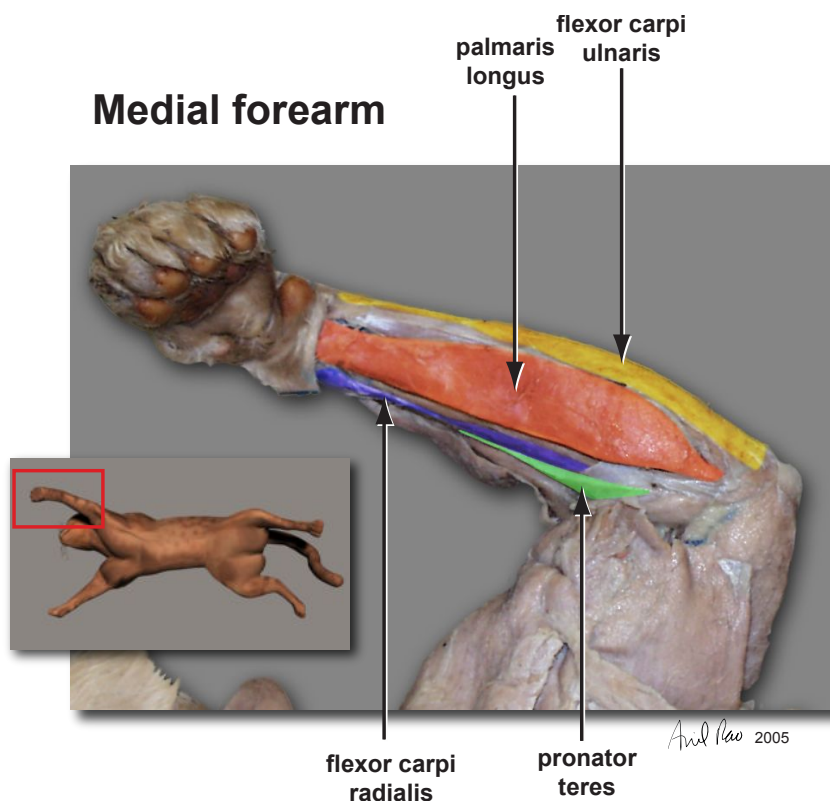

And Rao 2005

Lateral Thigh



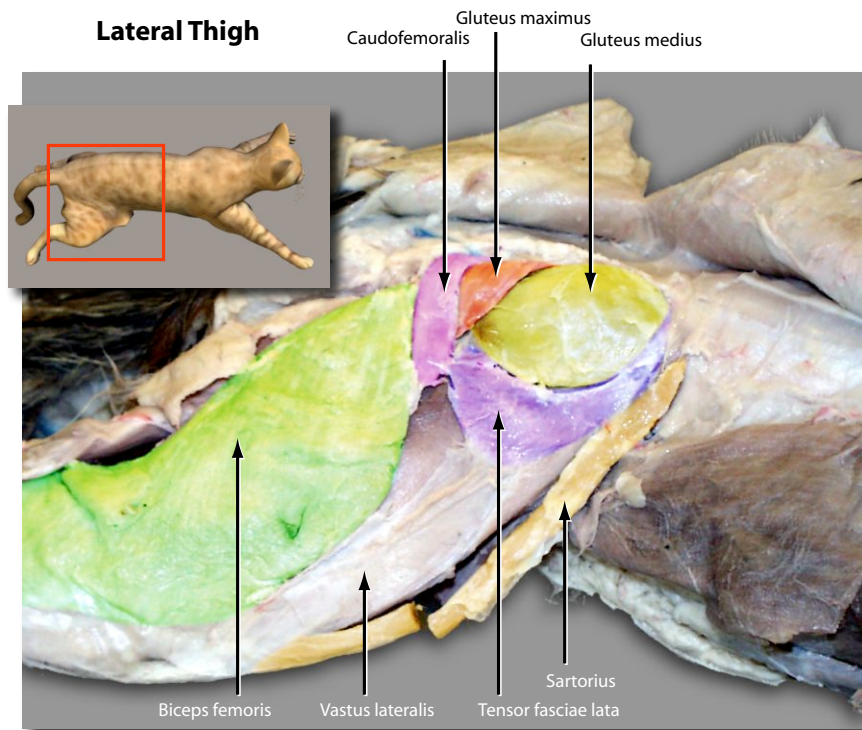

April Rao 2005

MEDIAL THIGH Superficial muscles





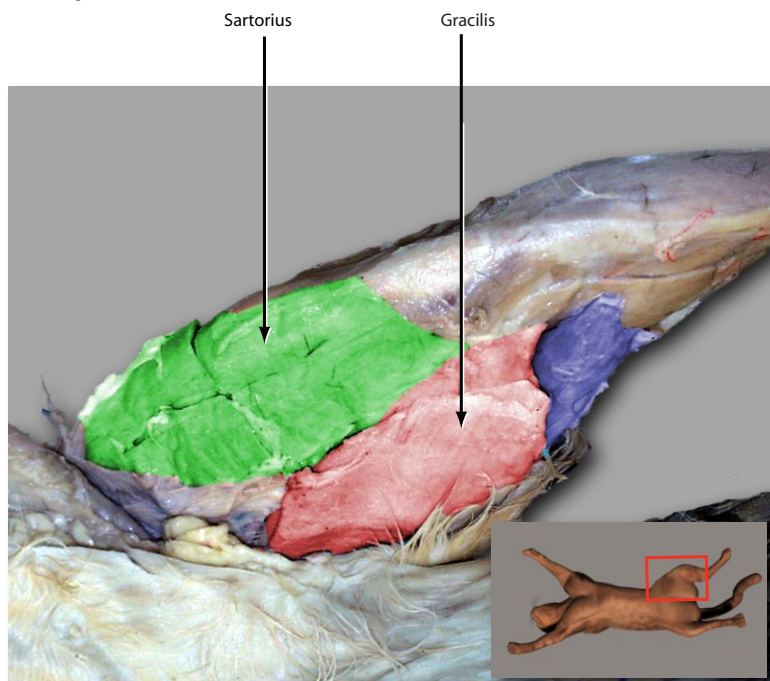

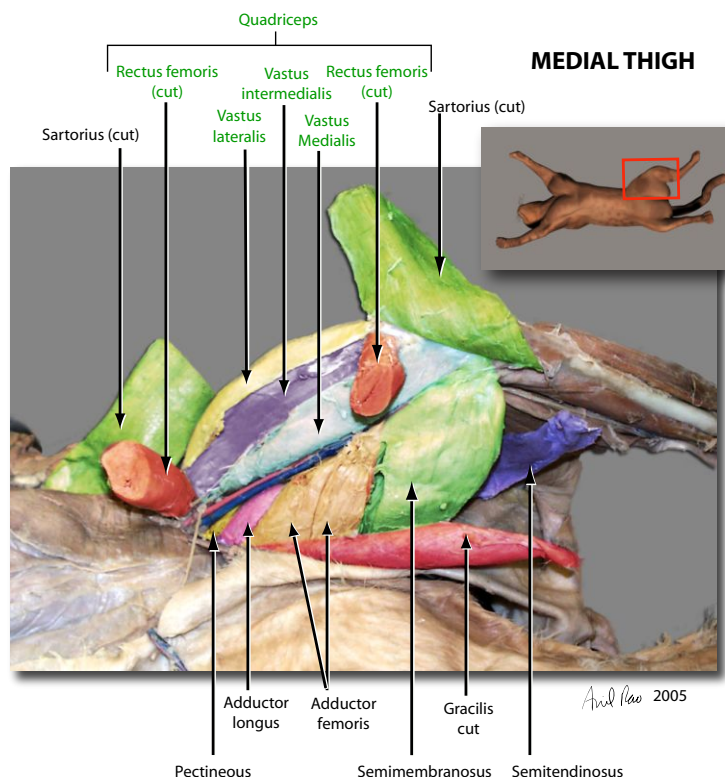

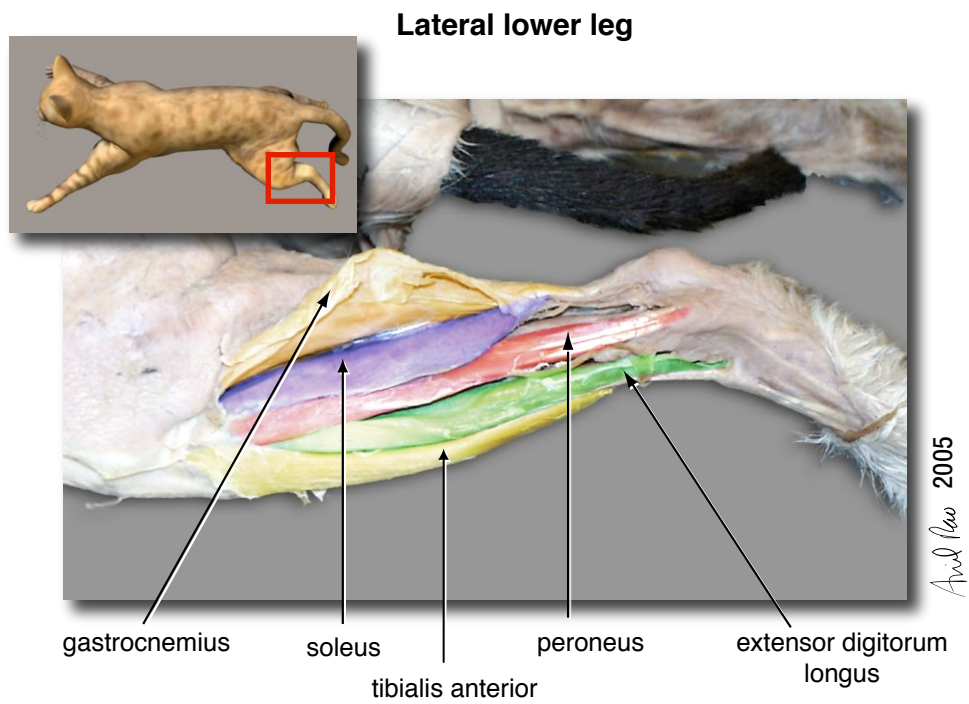

MEDIAL LOWER LIMB

