Digestive system- teeth, parotid gland



Digestive system-parotid duct



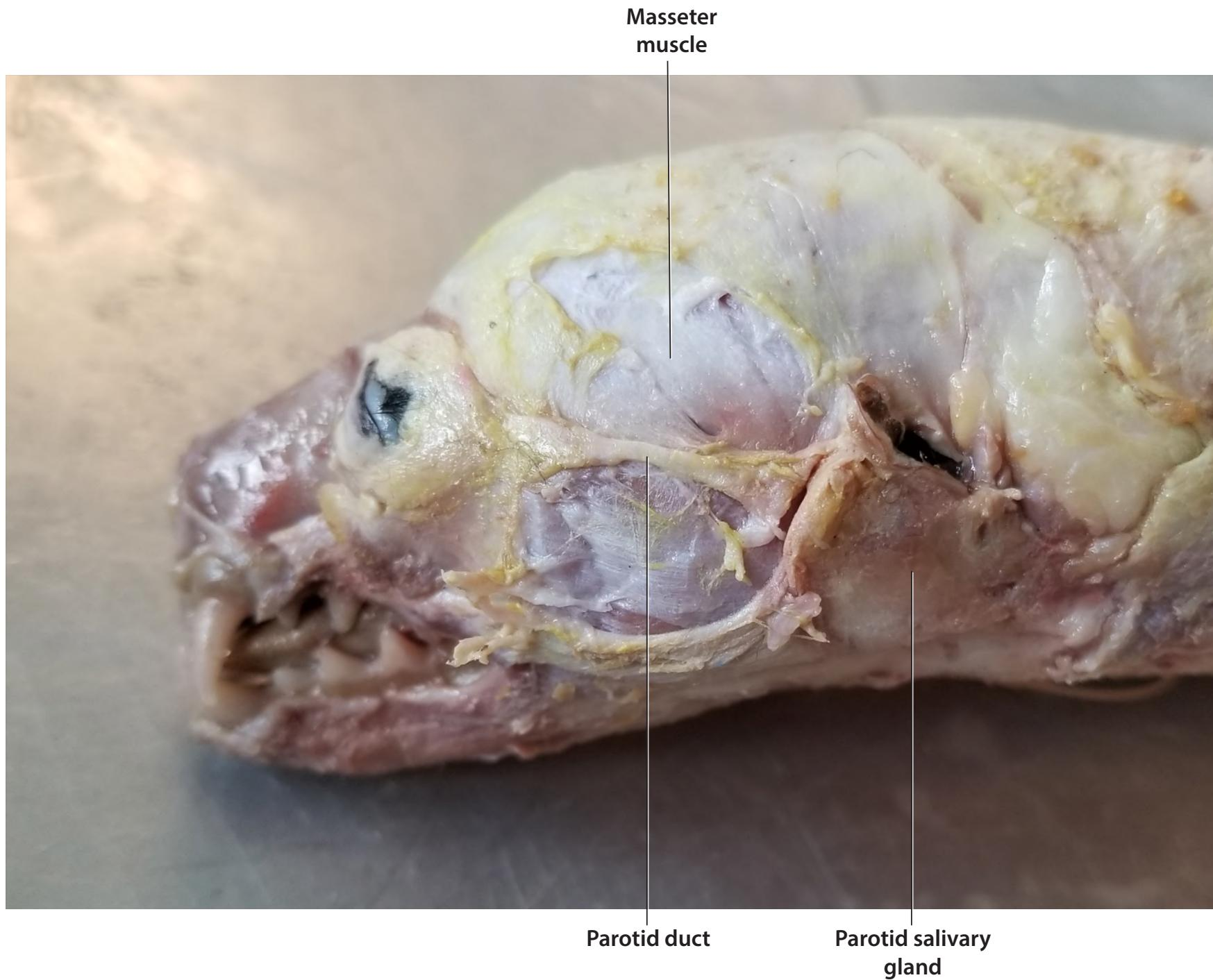

Digestive system- esophagus

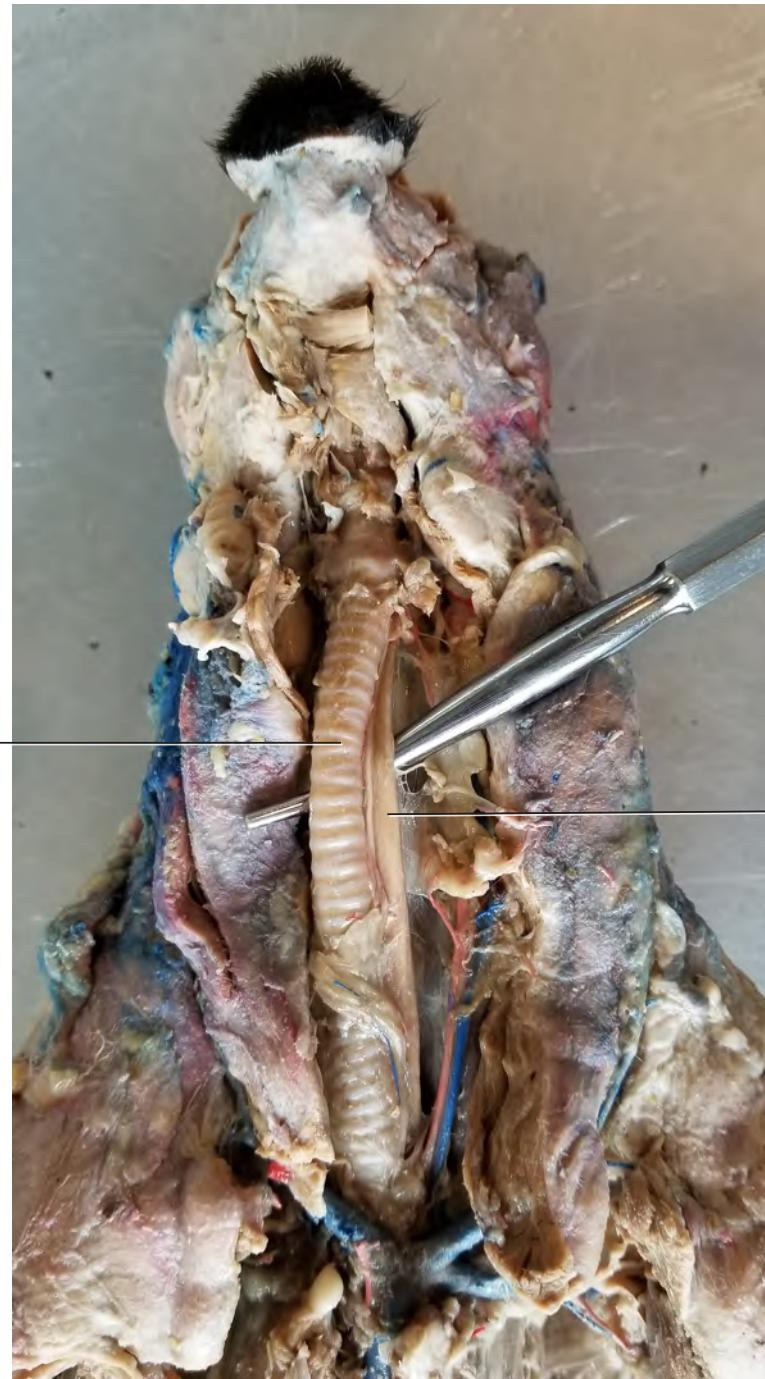

Trachea

Probe under trachea
and esophagus

Esophagus

Digestive system- teeth, parotid gland



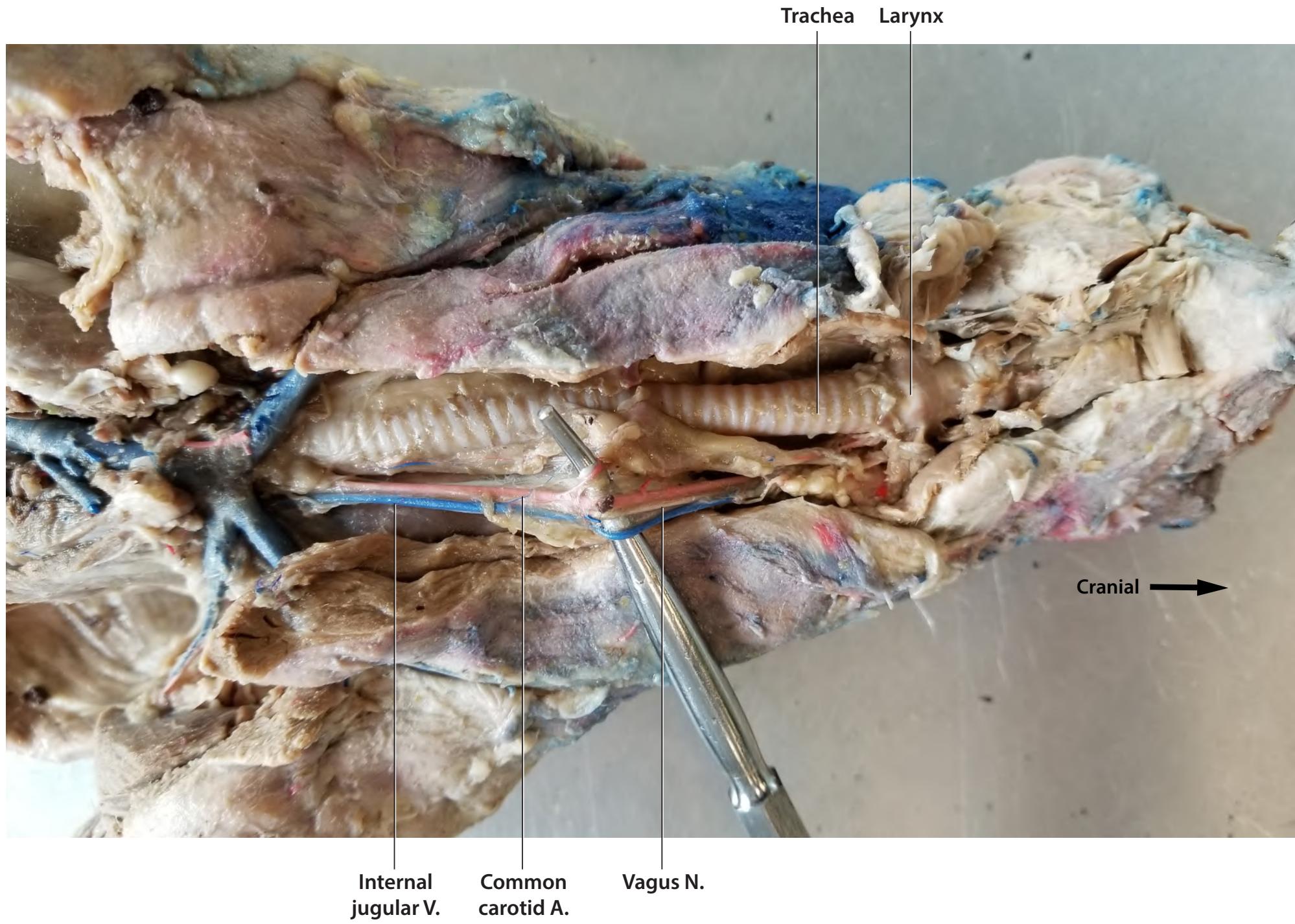

Digestive system- stomach and liver



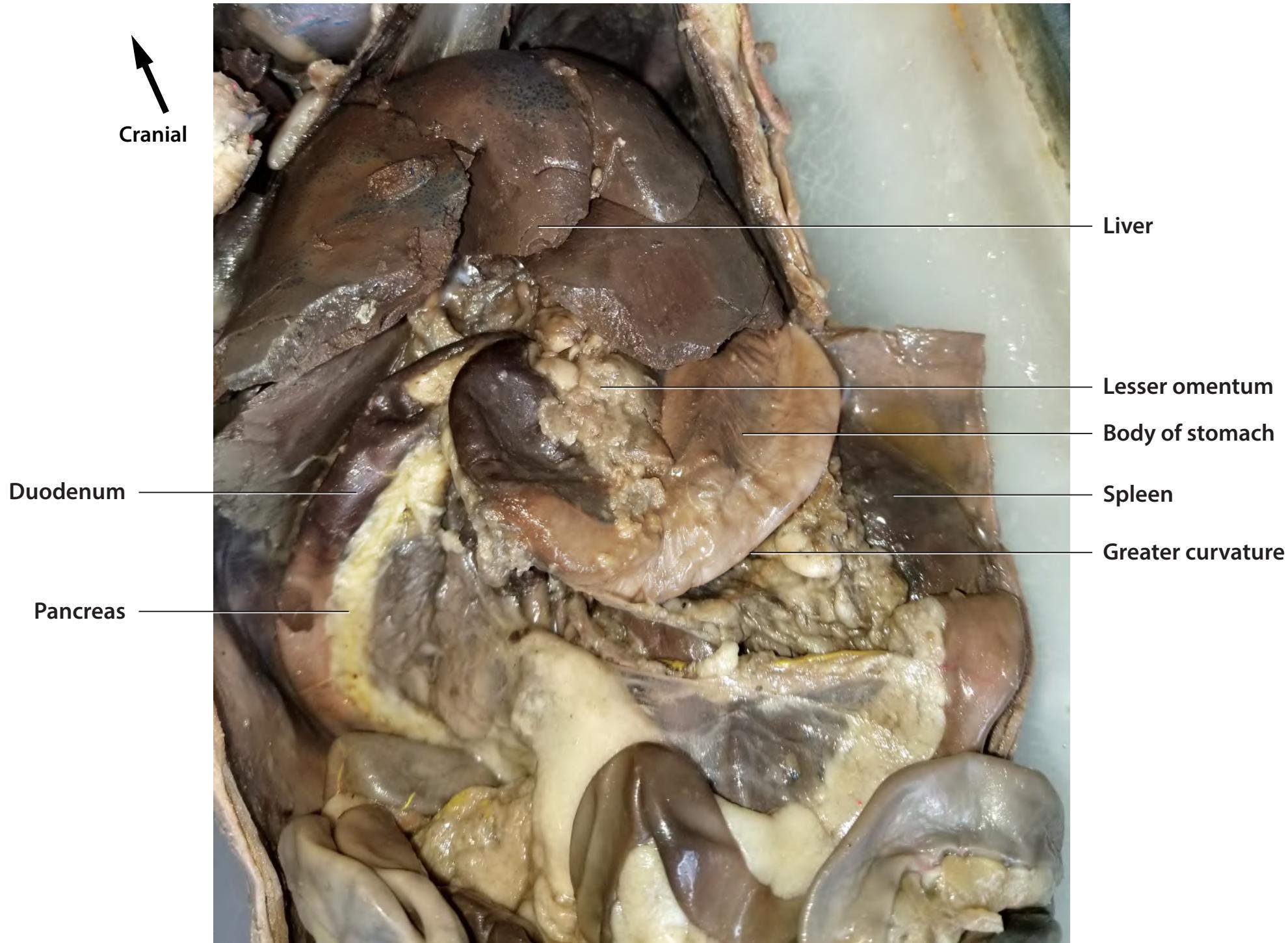

Digestive system- stomach closeup



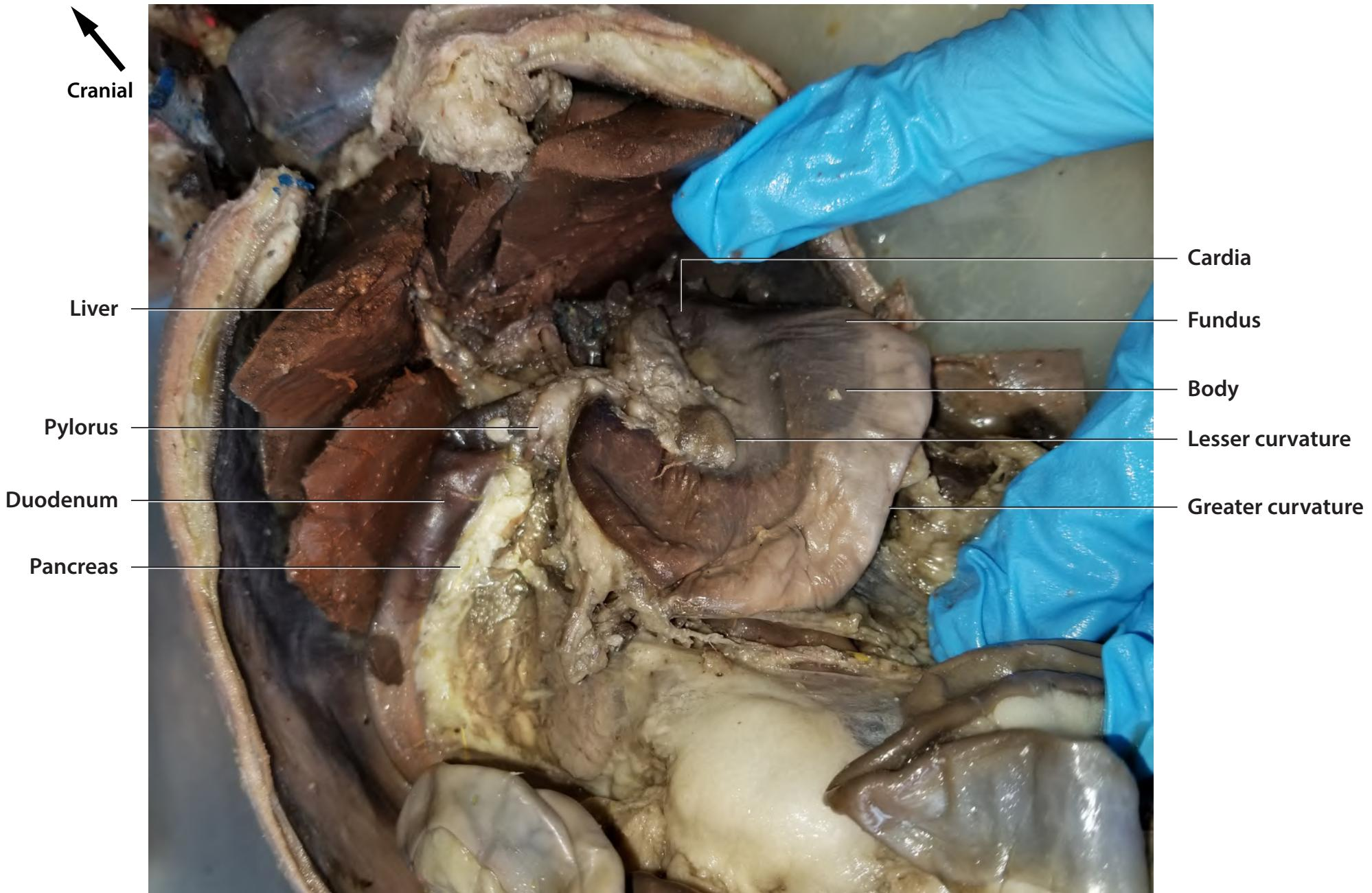

Digestive system- falciform ligament



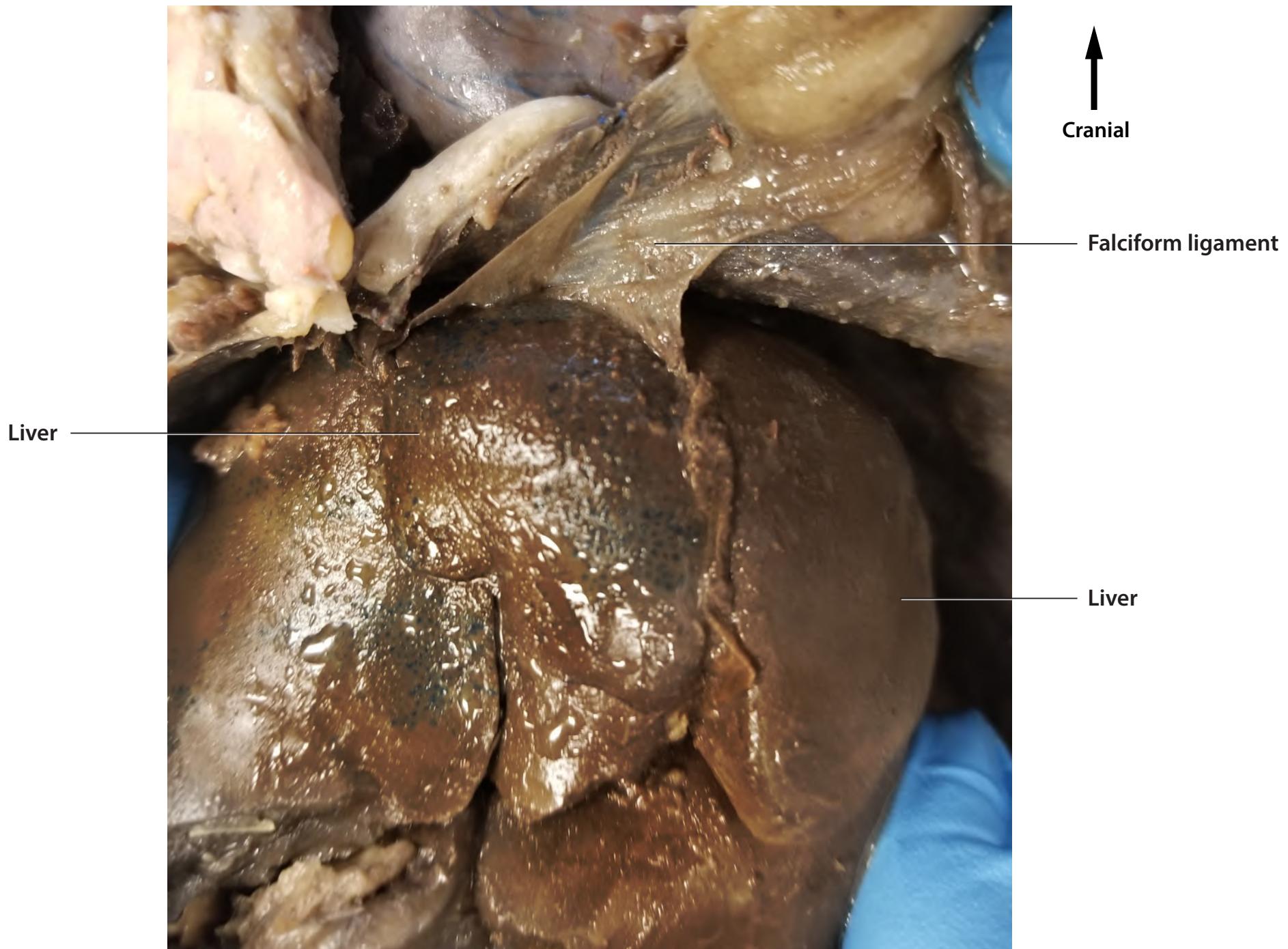

Digestive system- Jejunum

Pancreas

Duodenum

Cranial

Liver

Jejunum

Jejunum



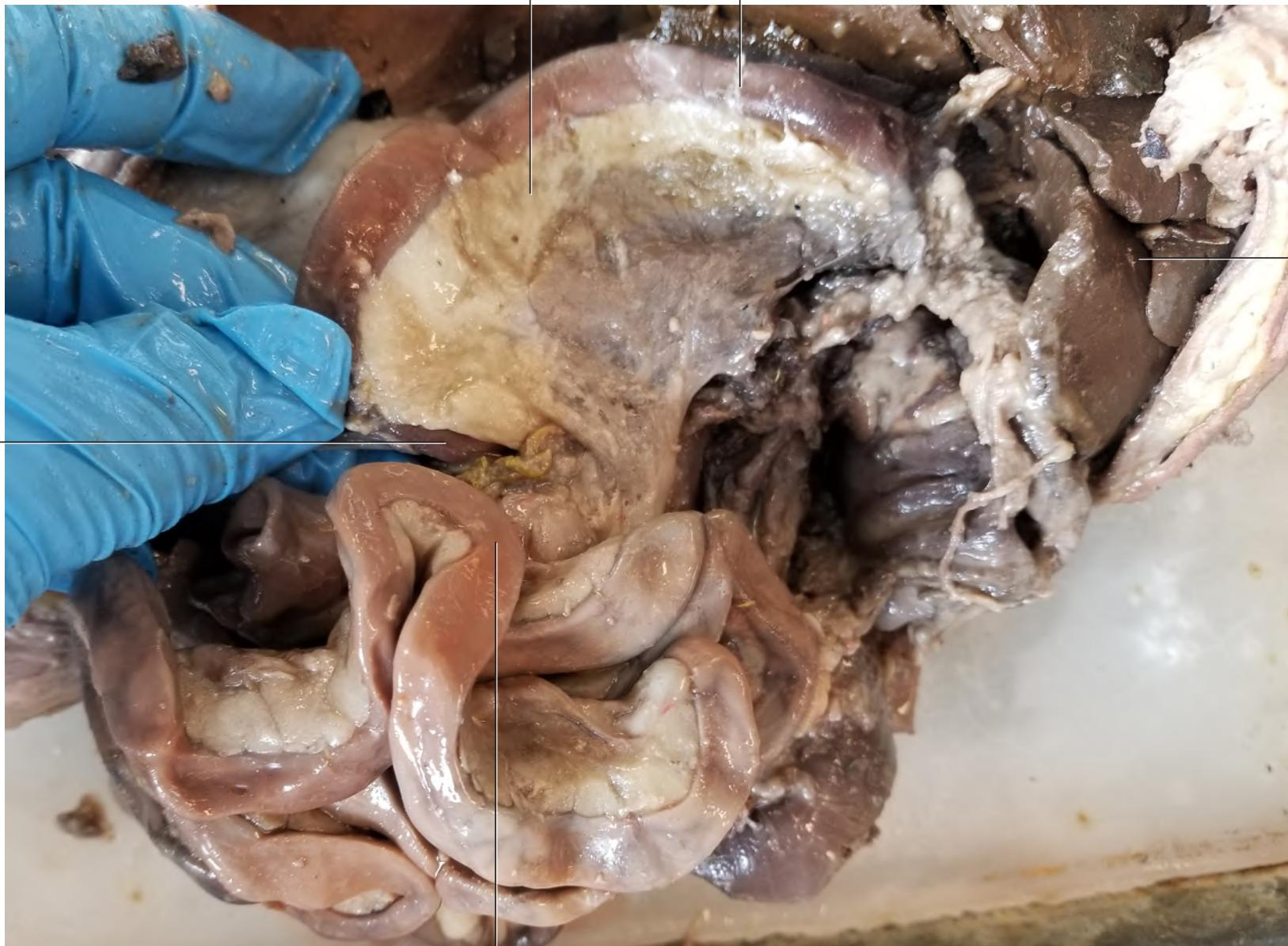

Endocrine-digestive system: pancreas

Liver



Cranial

Duodenum



Stomach

Pancreas



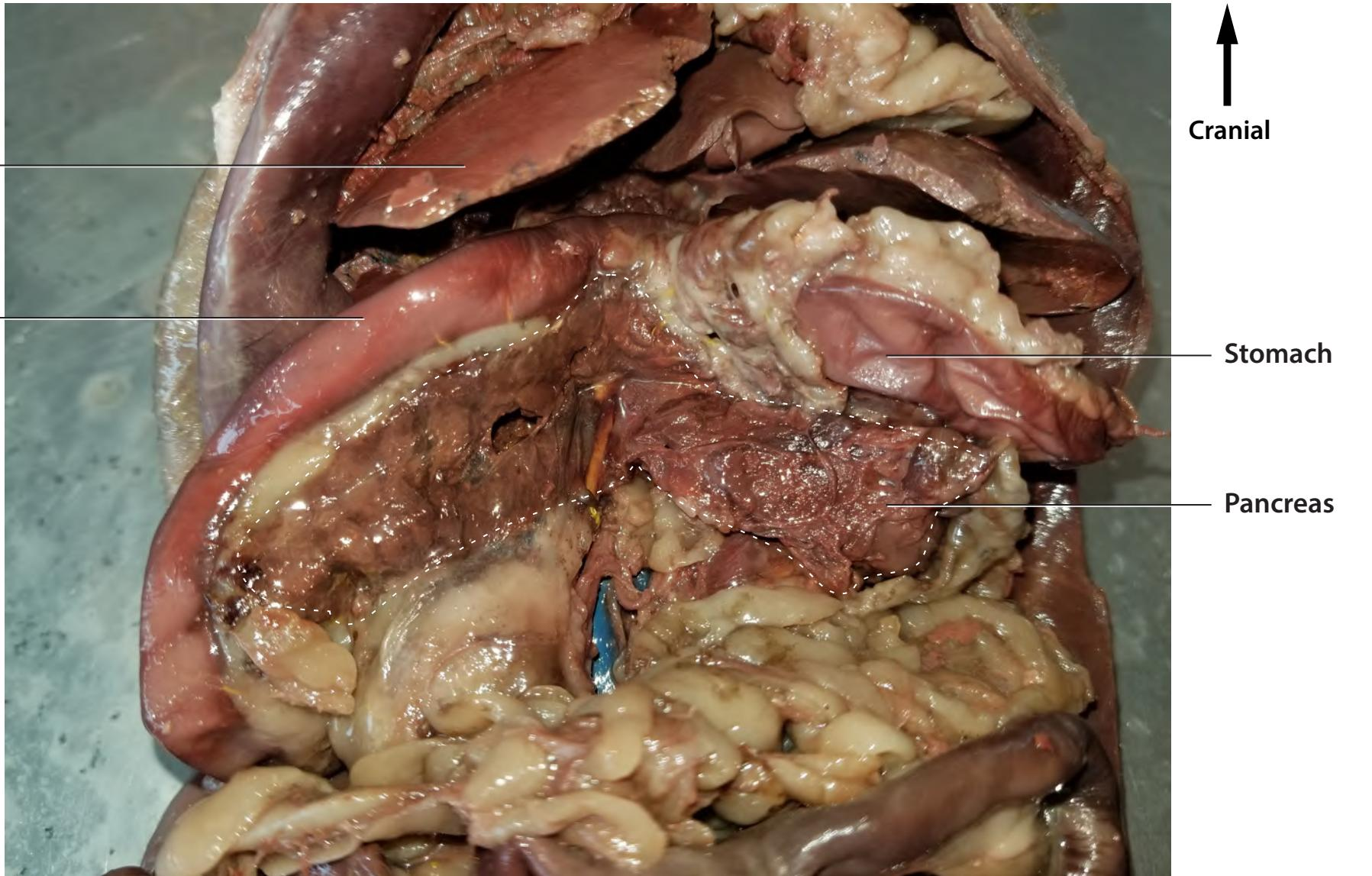

Digestive system- mesentery



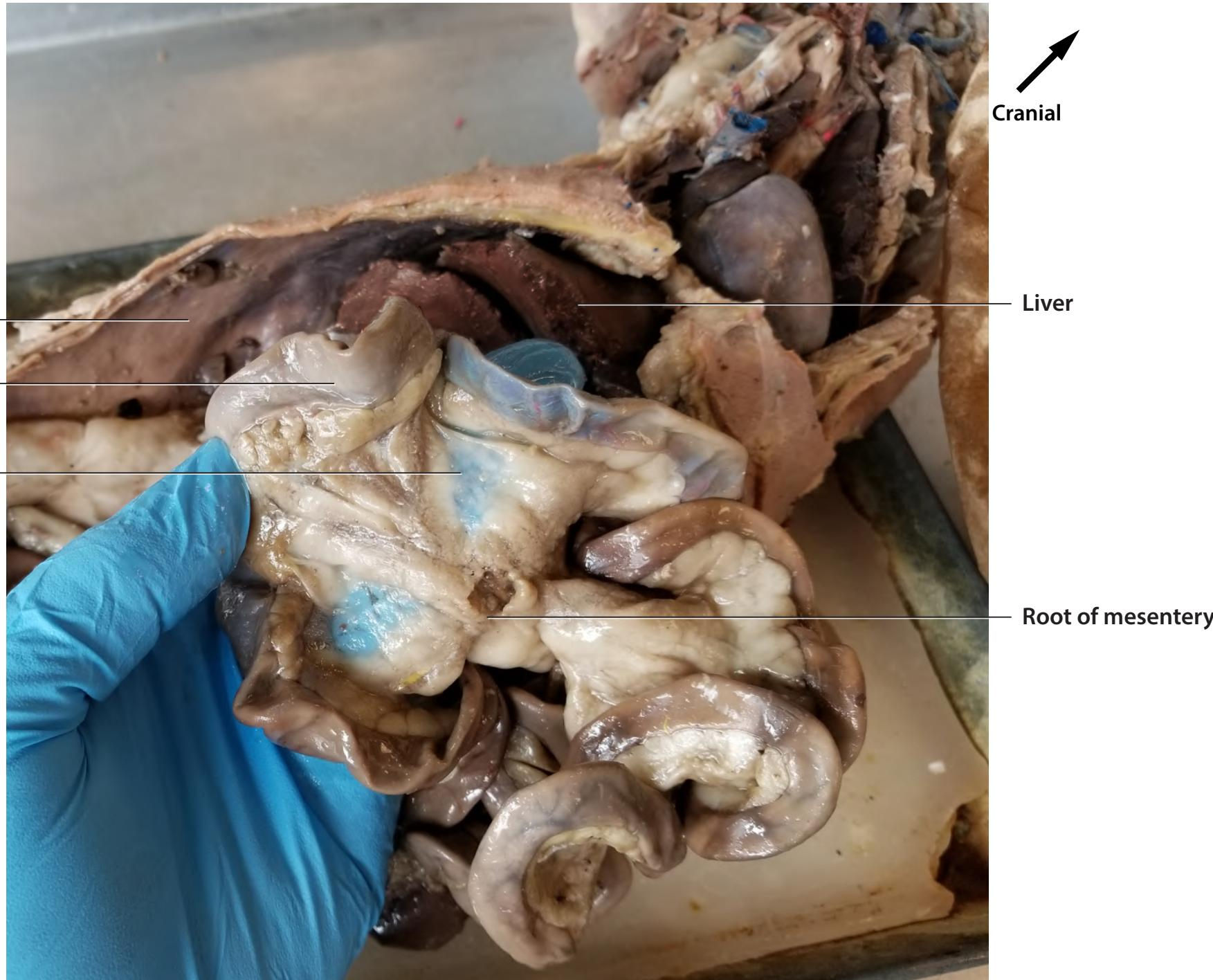

Digestive system- greater omentum, spleen



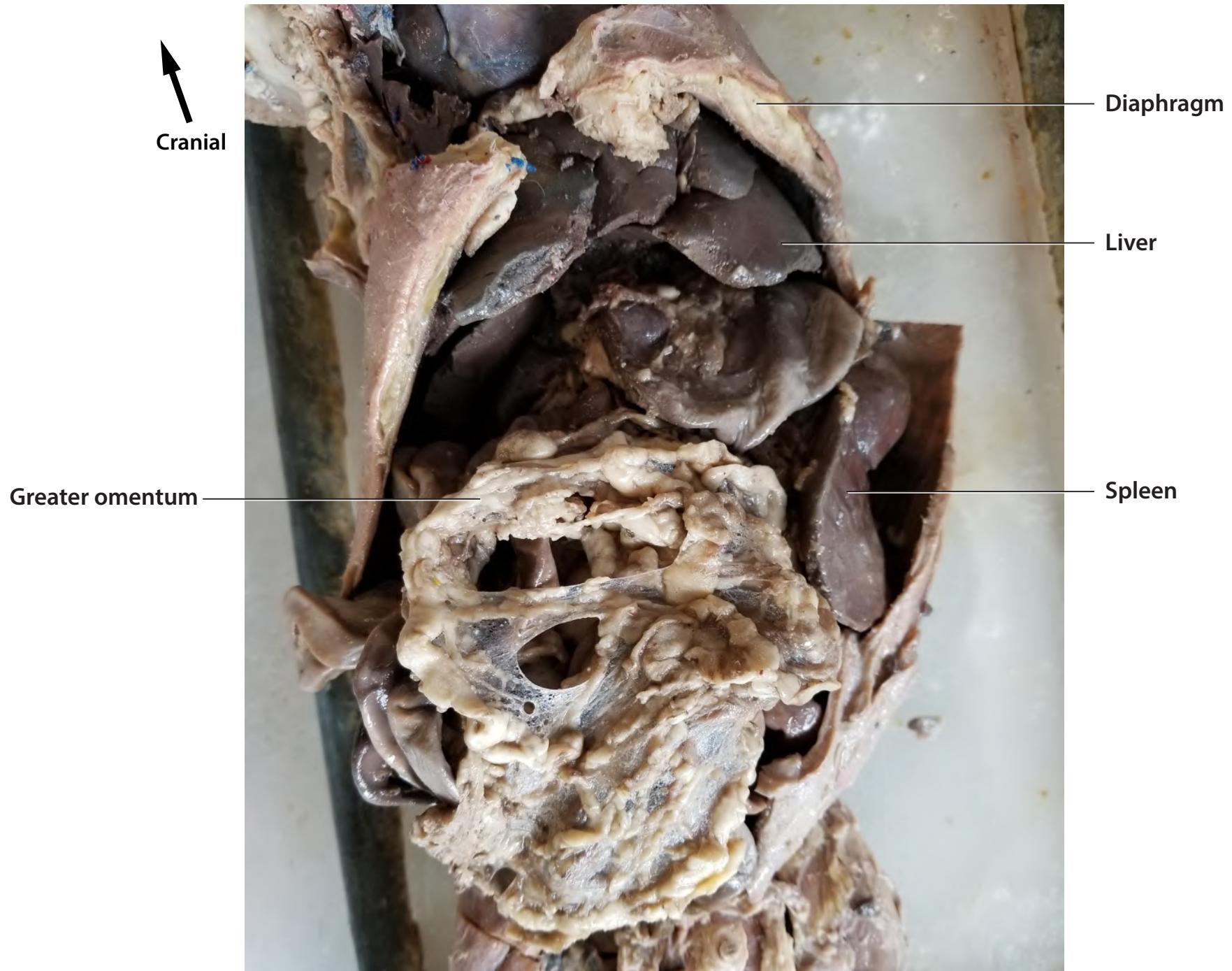

Digestive system- bile duct



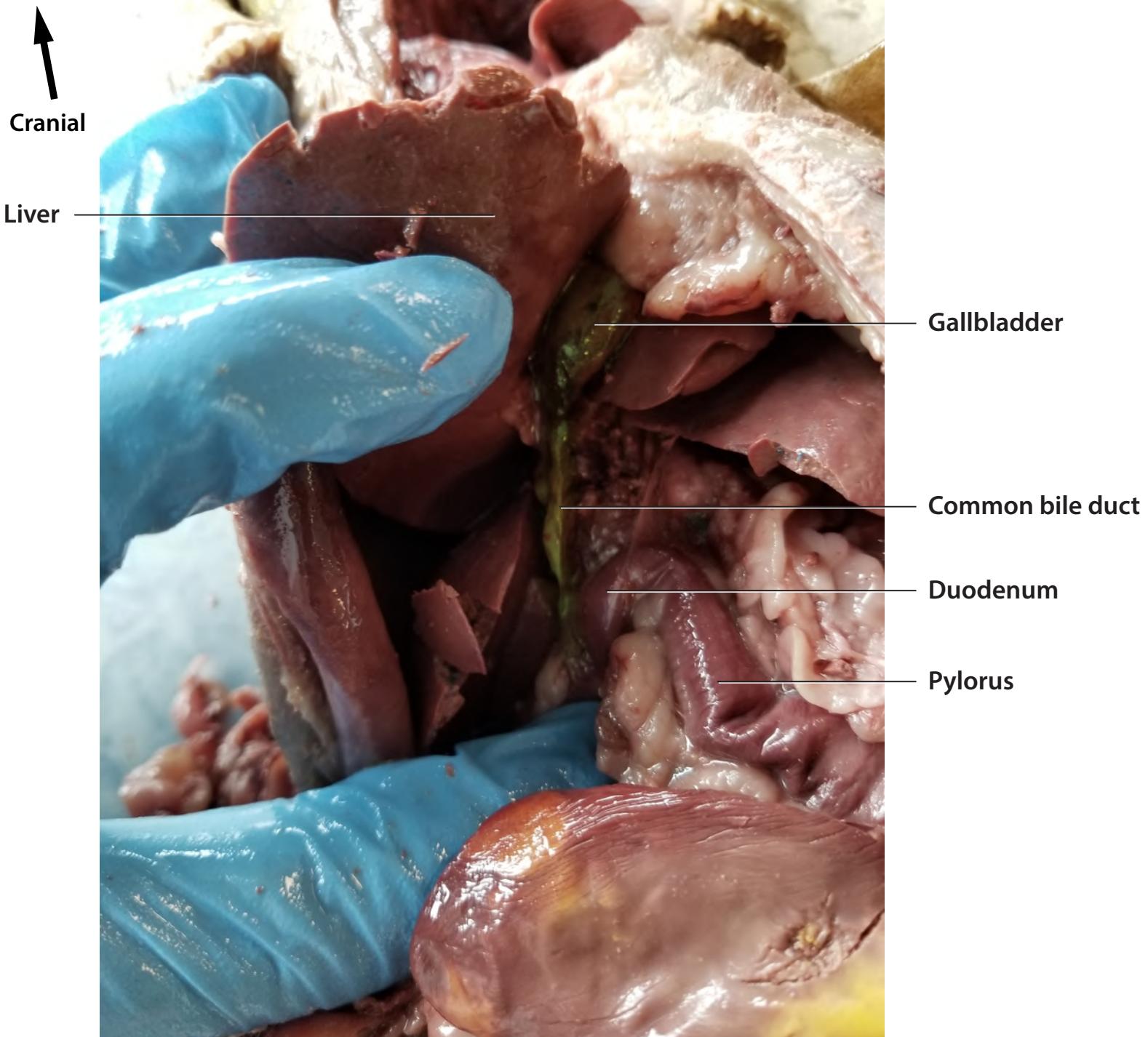

Digestive system- bile duct



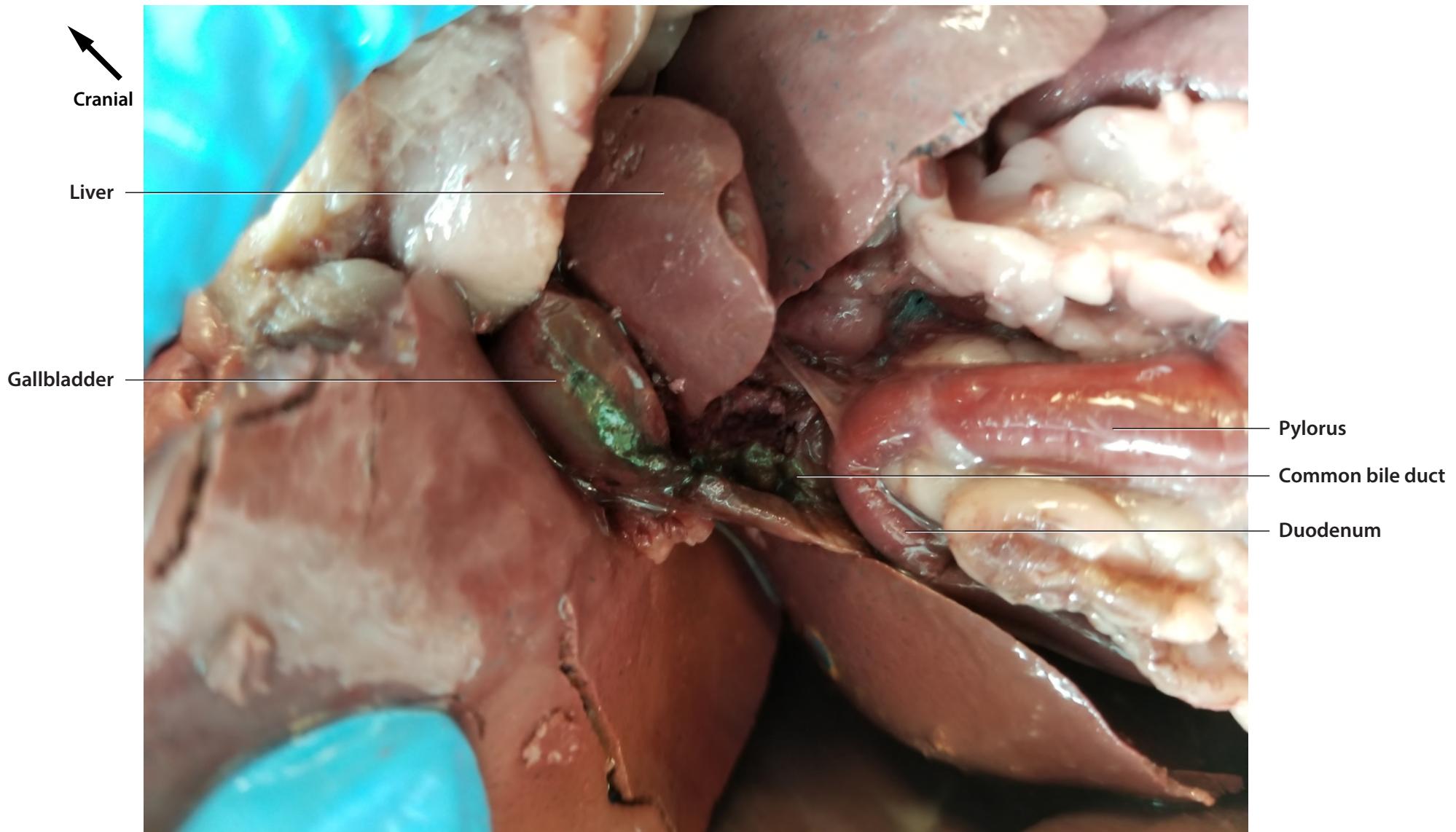

Digestive system- large intestine



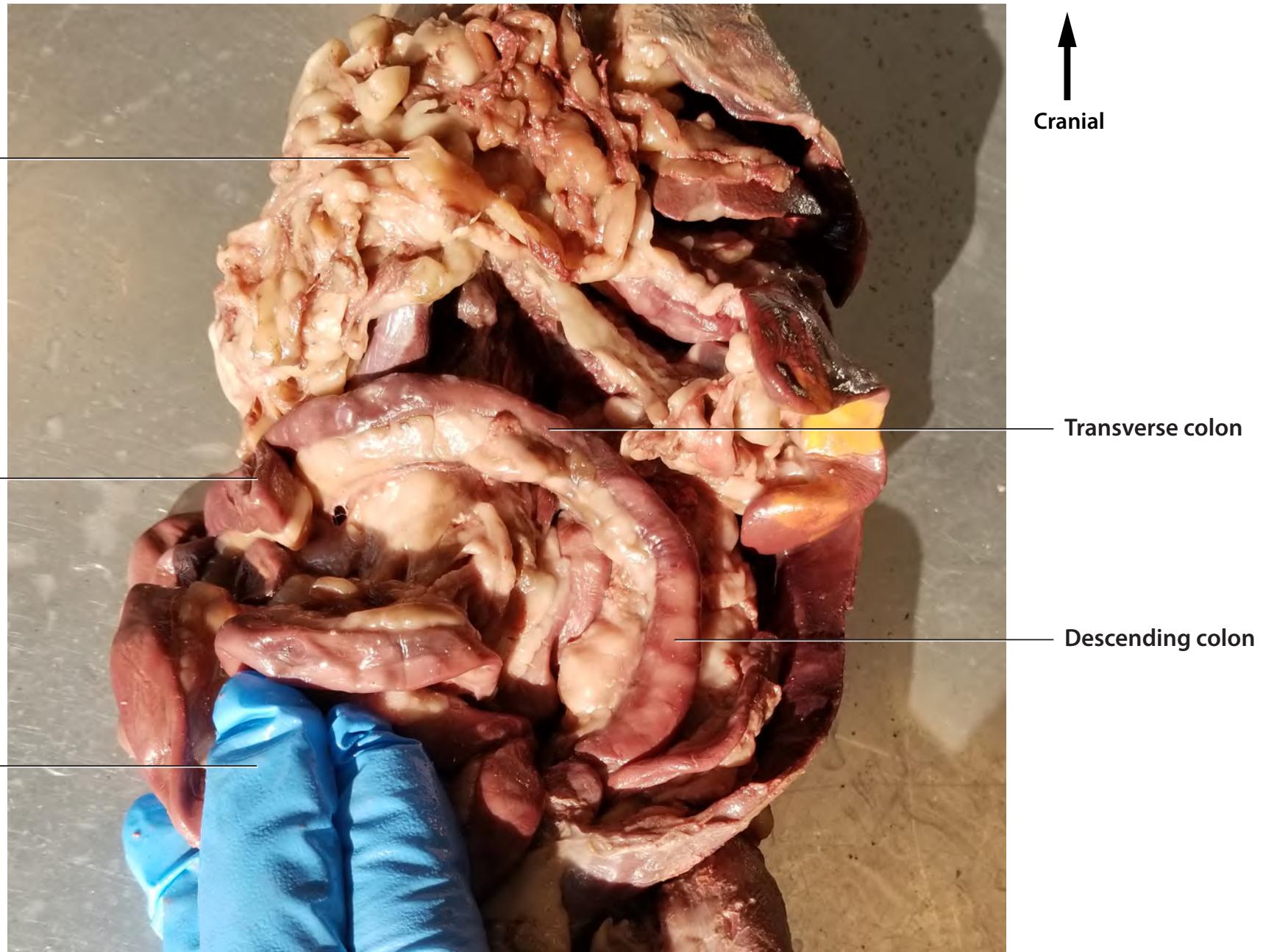

Digestive system- large intestine

Greater omentum

Transverse colon

Ascending colon

Iliocolic junction

Ileum



Cranial

Descending colon

Jejunum



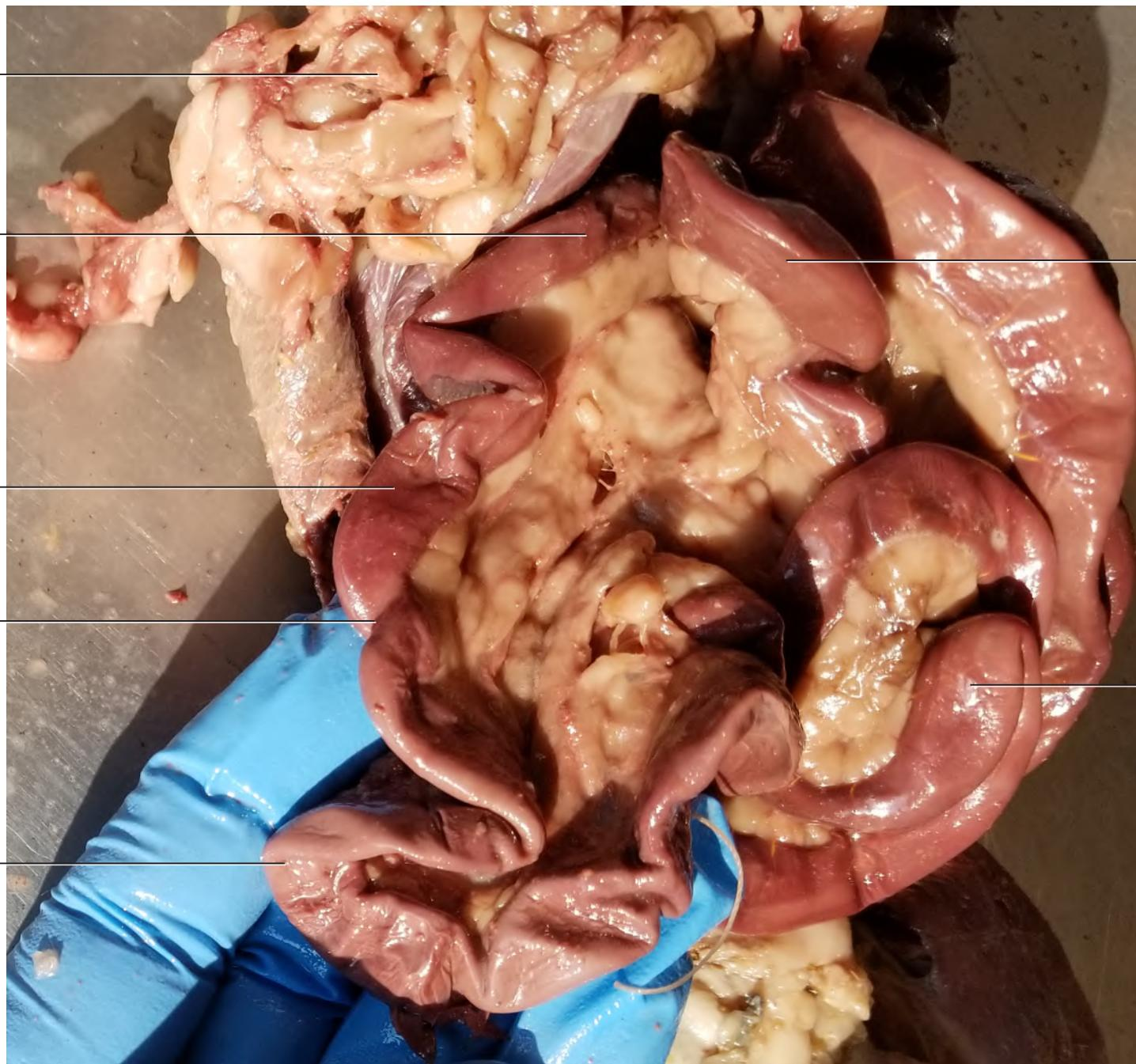

Digestive system- colon, rectum

