Left medial arm

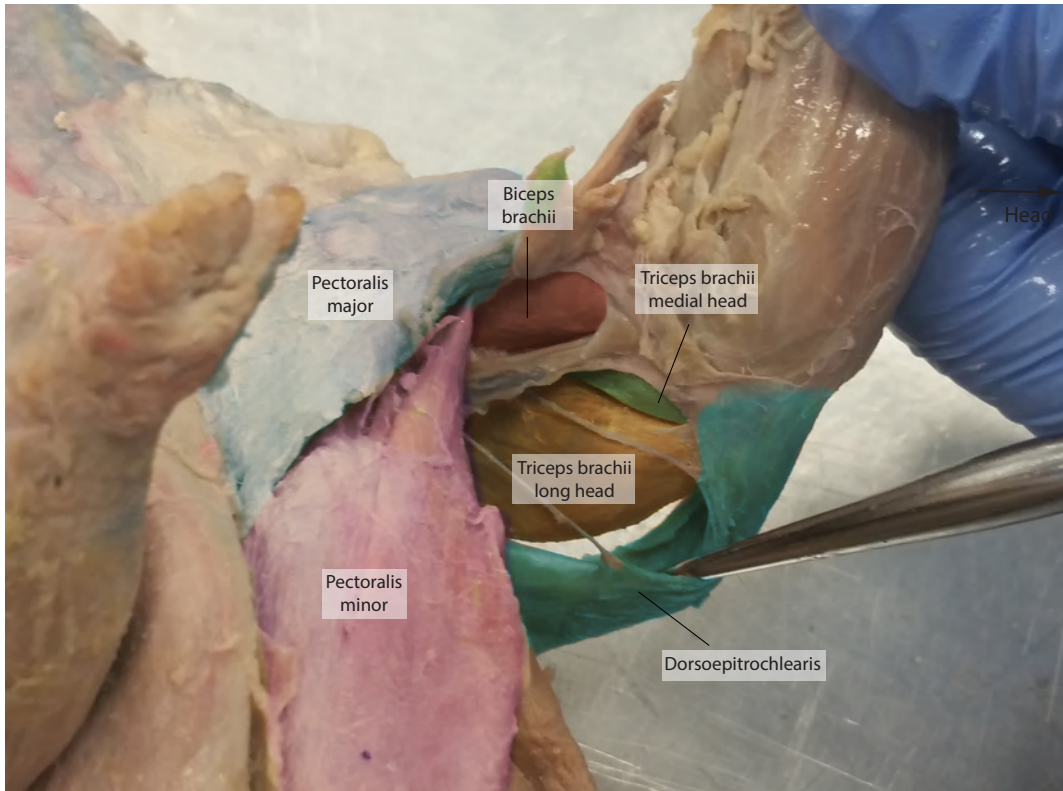

Medial left arm

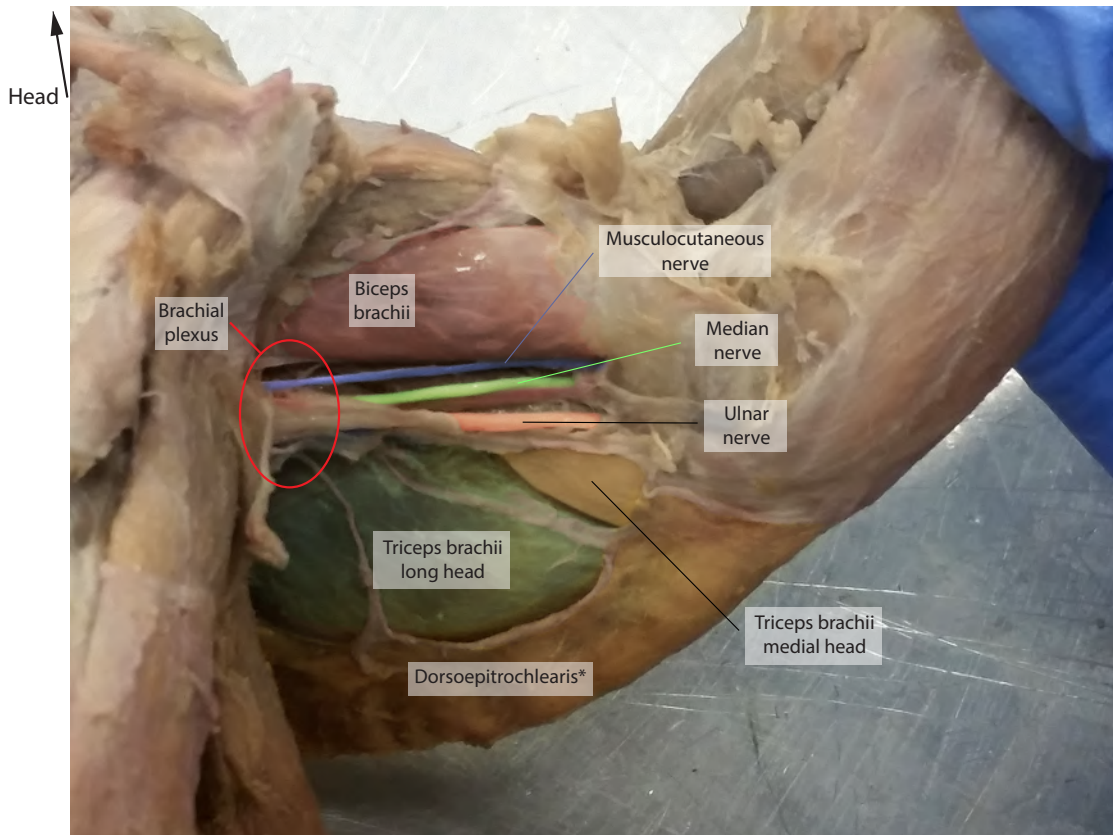

* Note the dorsoepitrochlearis is not present in most humans as it is incorporated into the latissimus dorsi.

Left lateral view with arm pulled cranially and abducted slightly



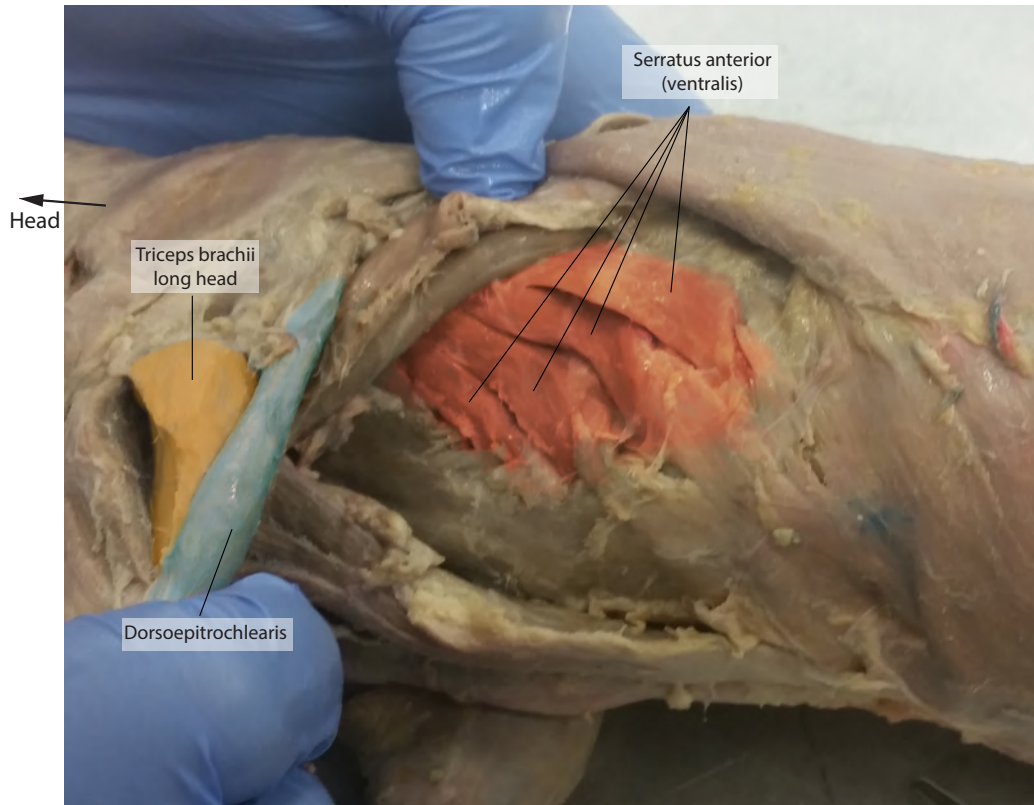

Left lateral view



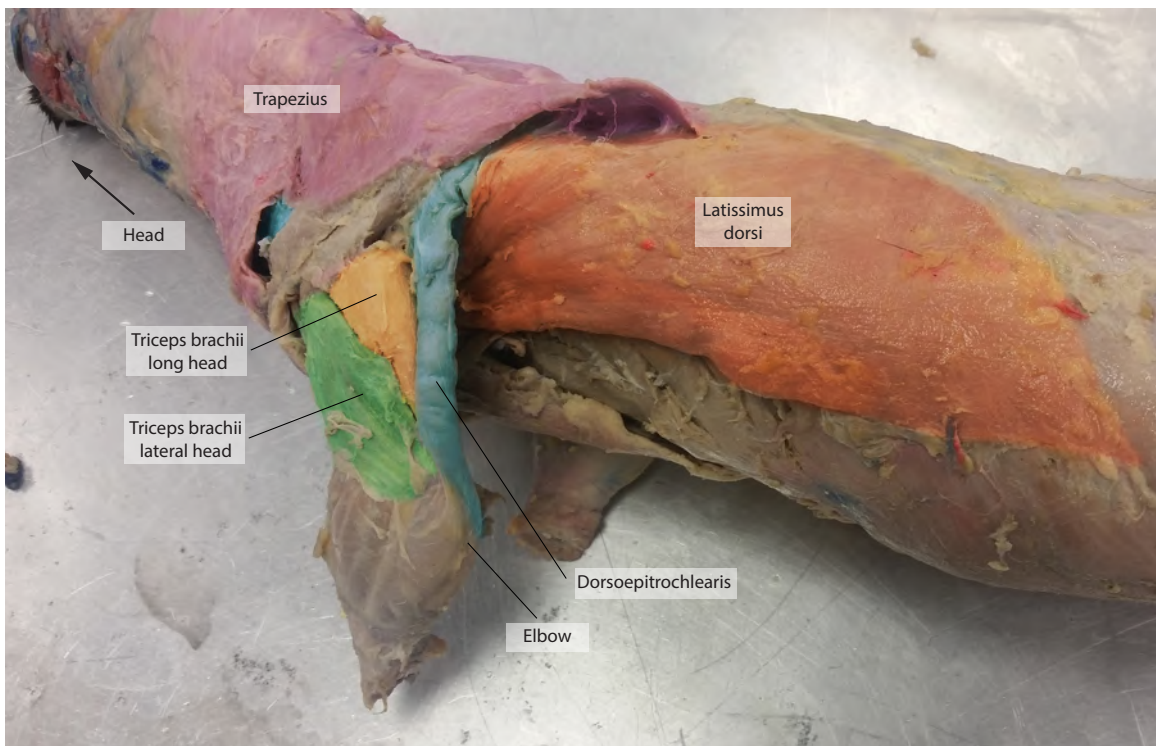

Left lateral view
of arm and shoulder



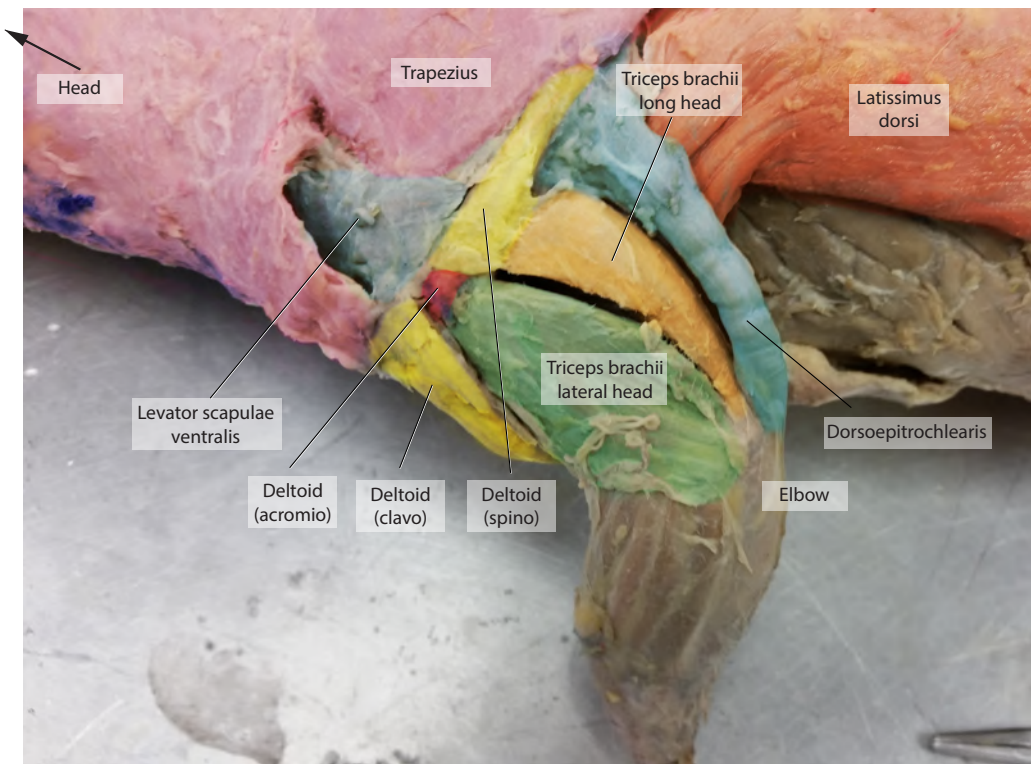

Left lateral view

