Medial right thigh



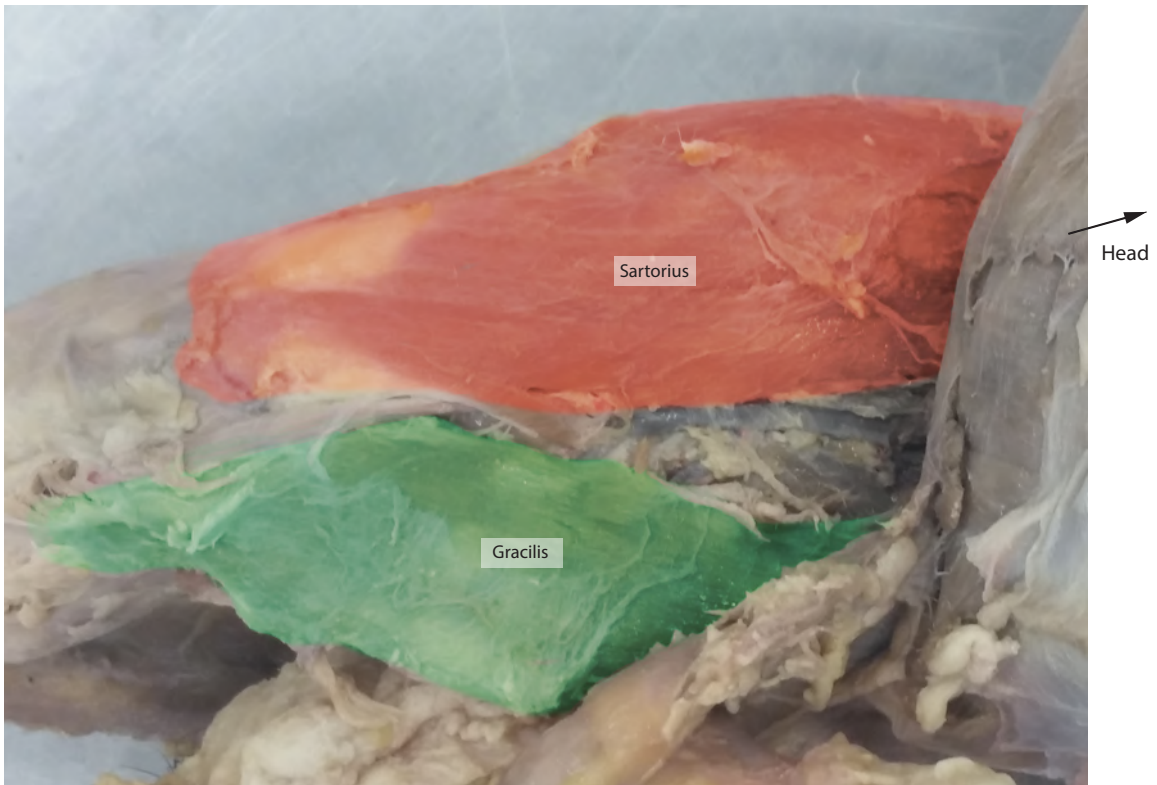

Medial right thigh



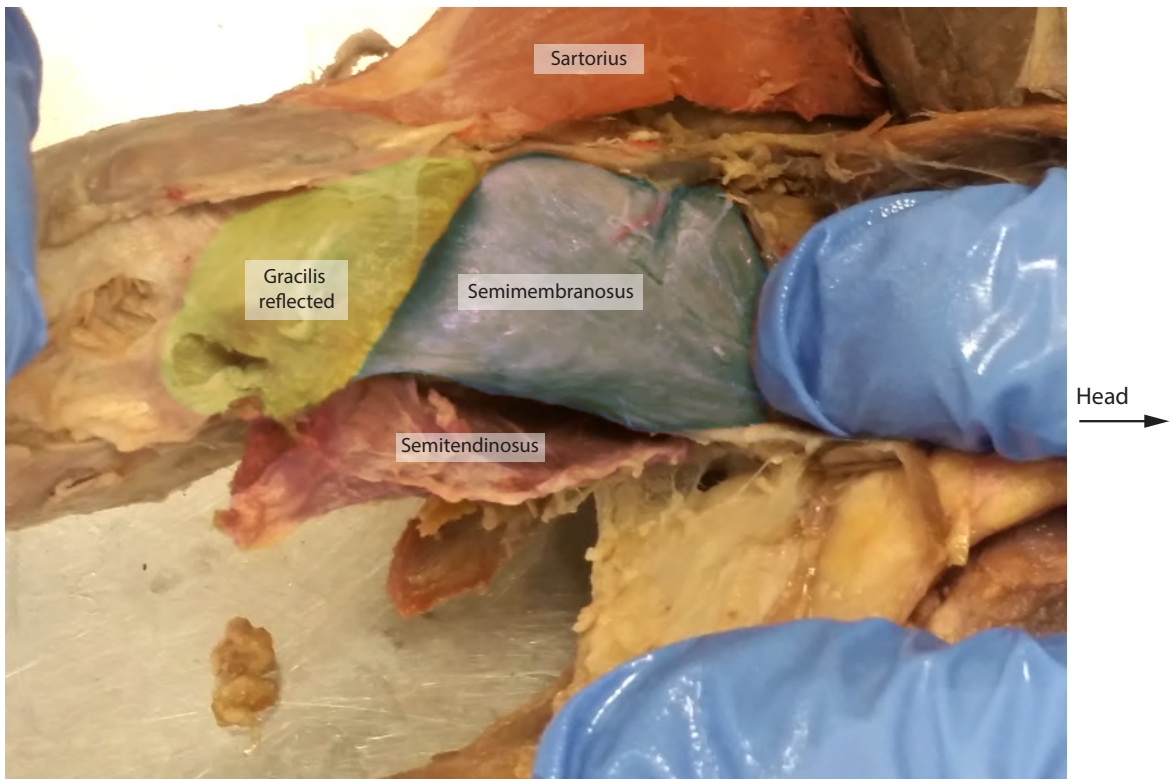

Right medial thigh



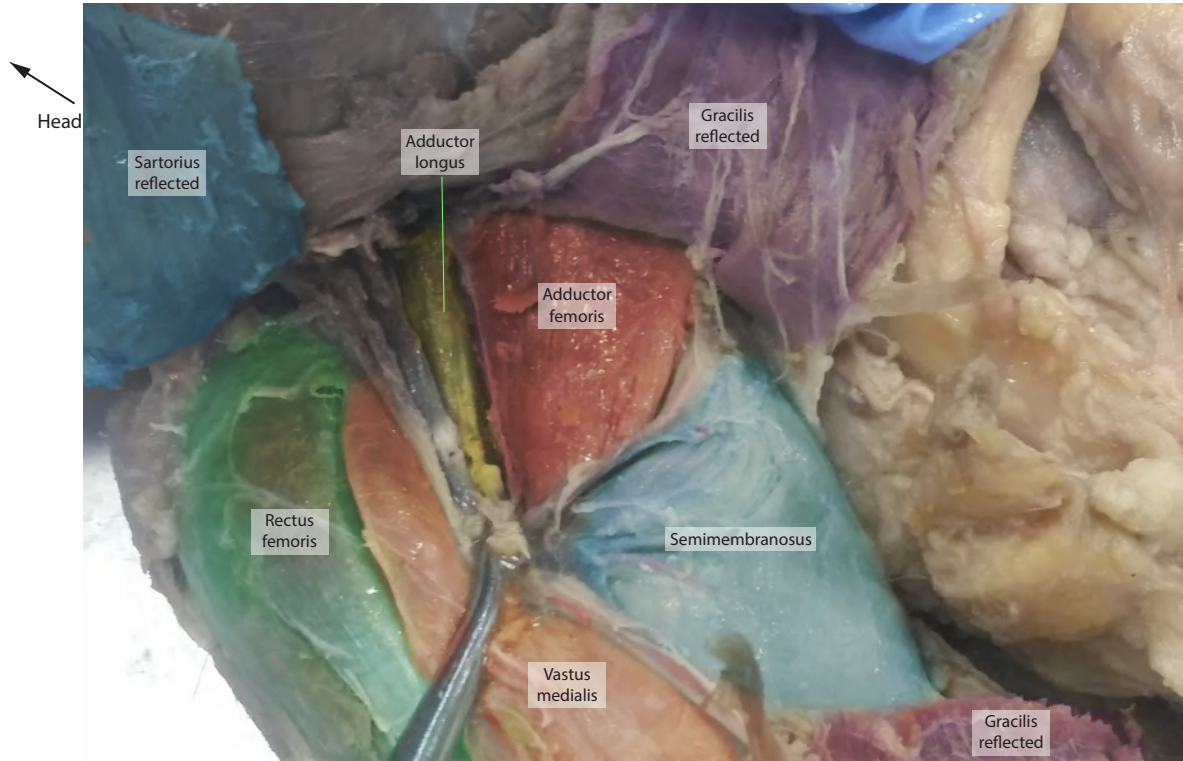

Medial right thigh

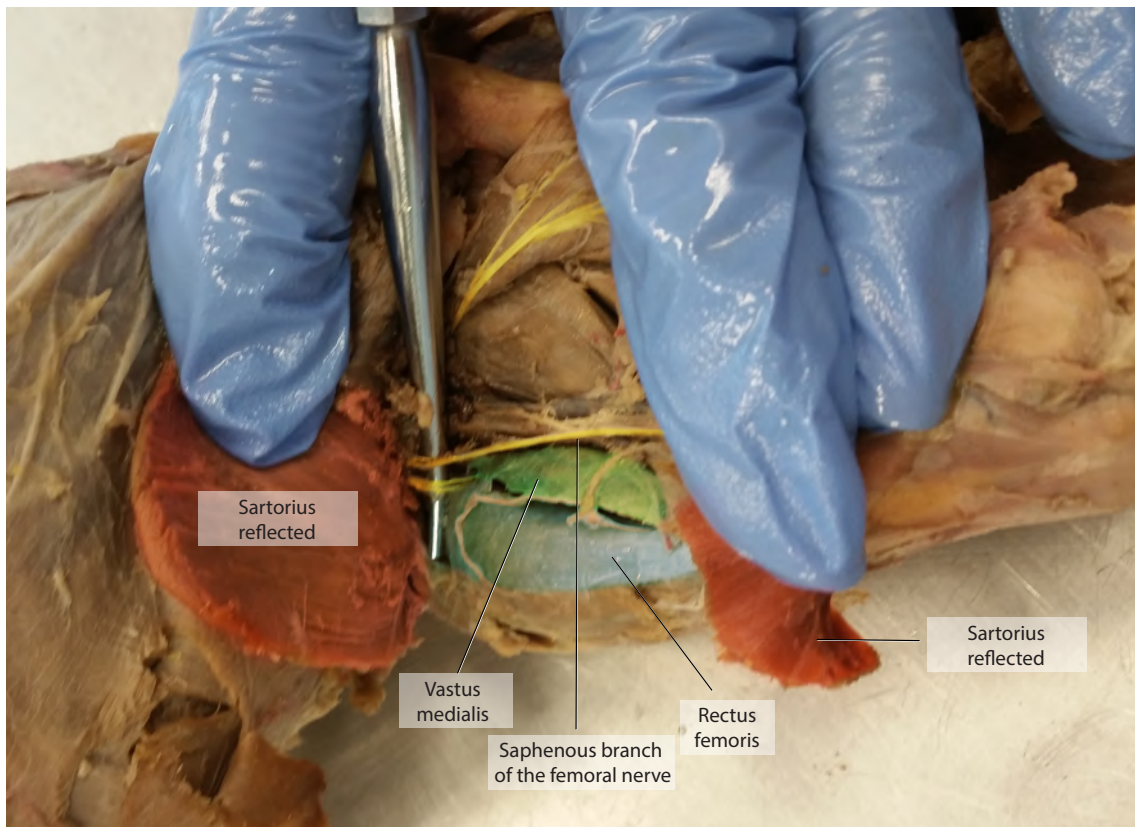

Medial right thigh: quadriceps femoris

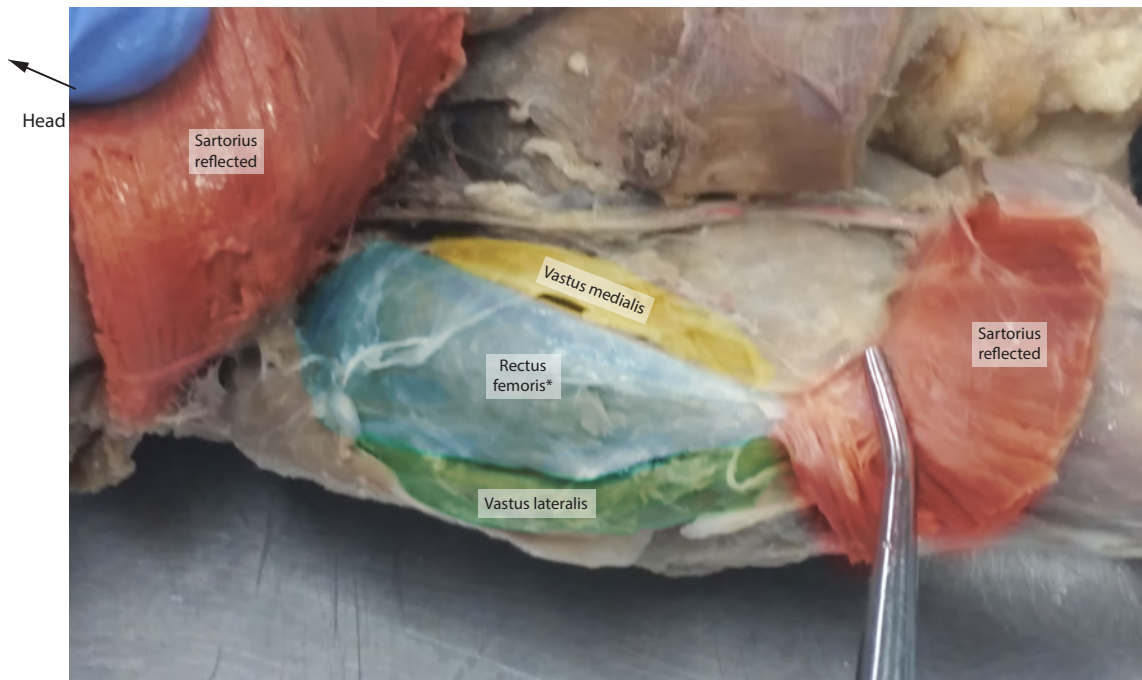

* Note : Vastus intermedius is deep to the rectus femoris.

Postero-lateral thigh

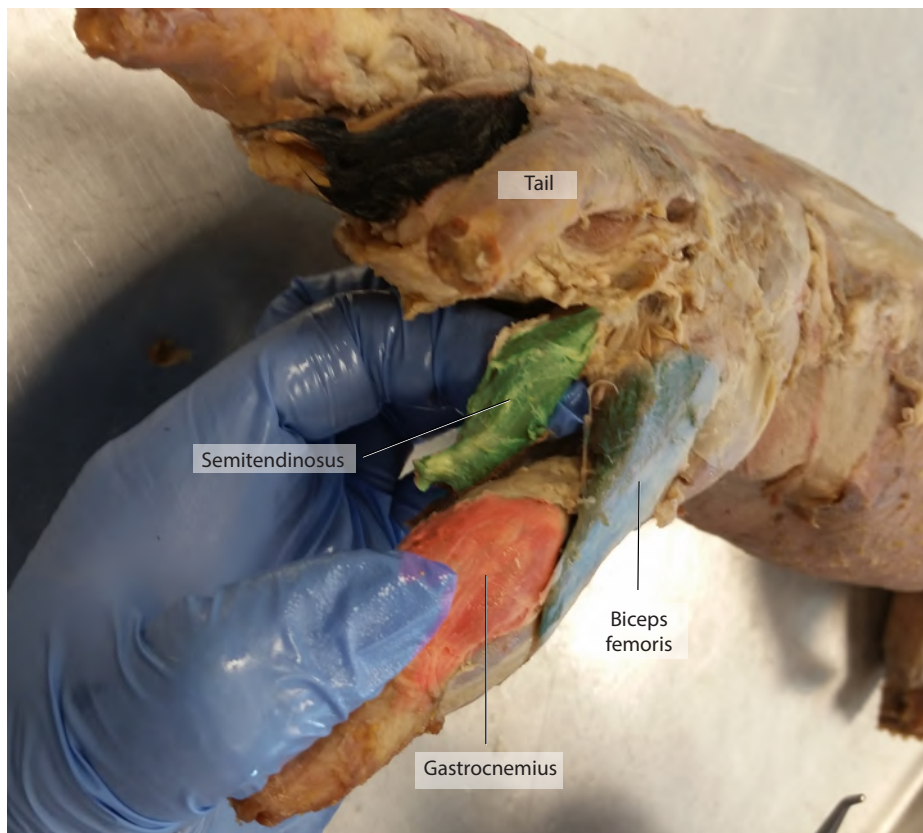

Lateral right thigh



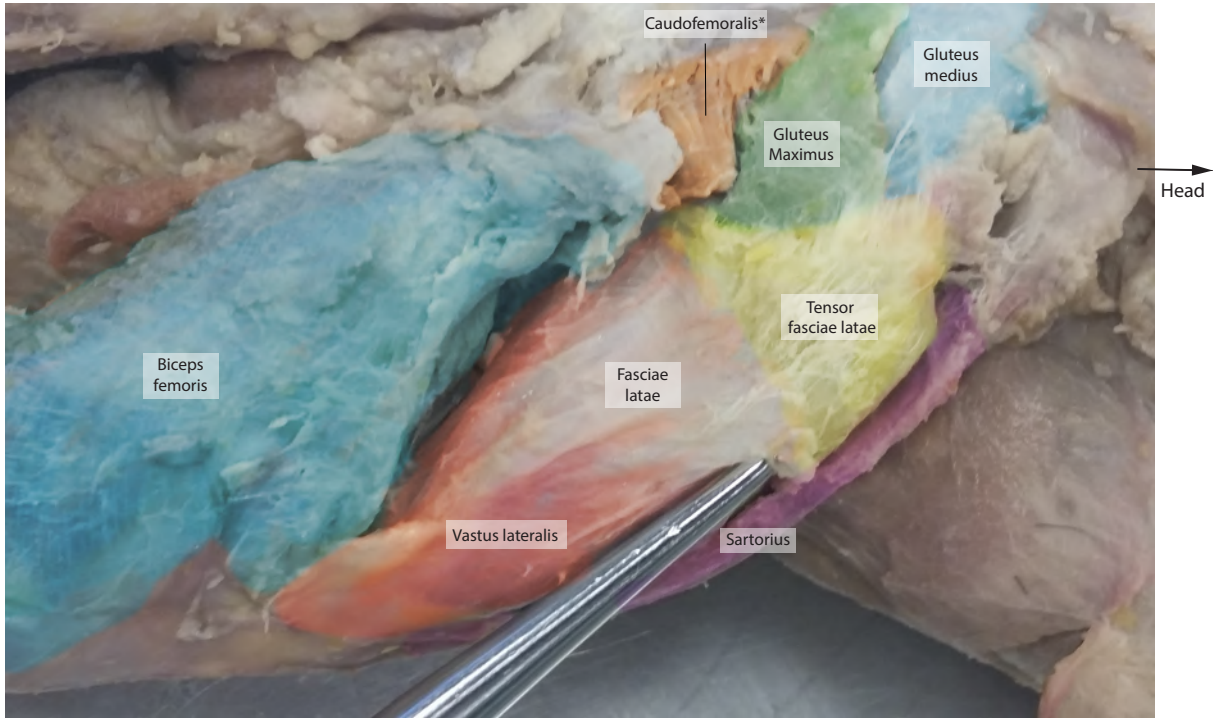

*Caudofemoralis: not in humans

Lateral right thigh



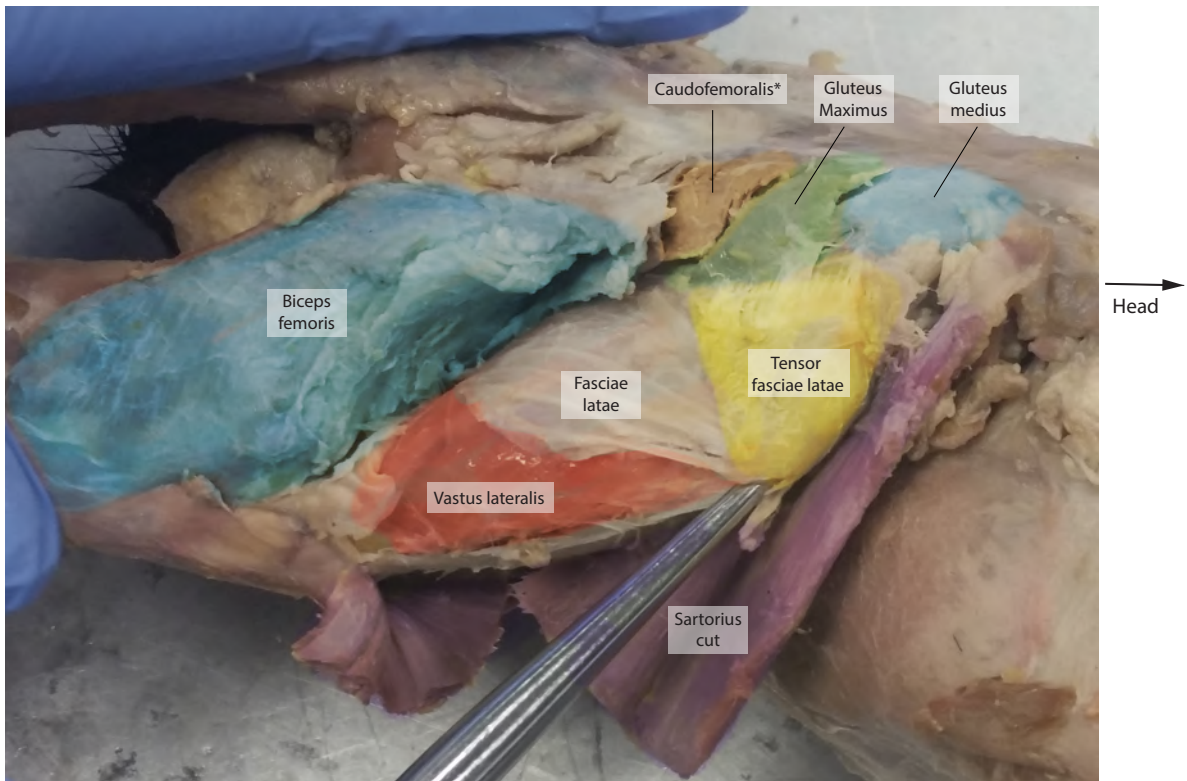

*Caudofemoralis: not in humans

Head

Lateral right thigh

